

# Oral Health Care for Patients with Epidermolysis Bullosa



# Oral Health Care for Patients with Epidermolysis Bullosa

Best Clinical Practice Guidelines October 2011



#### Clinical Editor: Susanne Krämer S. Methodological Editor: Julio Villanueva M.

#### Authors:

Prof. Dr. Susanne Krämer Dr. María Concepción Serrano Prof. Dr. Gisela Zillmann Dr. Pablo Gálvez Prof. Dr. Julio Villanueva Dr. Ignacio Araya Dr. Romina Brignardello-Petersen Dr. Alonso Carrasco-Labra Prof. Dr. Marco Cornejo Mr. Patricio Oliva Dr. Nicolás Yanine

#### Patient representatives:

Mr. John Dart Mr. Scott O'Sullivan

#### Pilot:

Dr. Victoria Clark Dr. Gabriela Scagnet Dr. Mariana Armada Dr. Adela Stepanska Dr. Renata Gaillyova Dr. Sylvia Stepanska

#### Review:

Prof. Dr. Tim Wright Dr. Marie Callen Dr. Carol Mason Prof. Dr. Stephen Porter Dr. Nina Skogedal Dr. Kari Storhaug Dr. Reinhard Schilke Dr. Anne W Lucky Ms. Lesley Haynes Ms. Lynne Hubbard Mr. Christian Fingerhuth

**Graphic design:** Ms. Isabel López

**Production:** Gráfica Metropolitana

Funding: DEBRA UK

#### © DEBRA International

This work is subject to copyright. ISBN-978-956-9108-00-6 Versión On line: ISBN 978-956-9108-01-3 Printed in Chile in October 2011

#### Editorial:

DEBRA Chile

#### Acknowledgement:

We would like to thank Coni V., María Elena, María José, Daniela, Annays, Lisette, Victor, Coni S., Esteban, Coni A., Felipe, Nibaldo, María, Cristián, Deyanira and Victoria for sharing their smile to make these Guidelines more friendly.







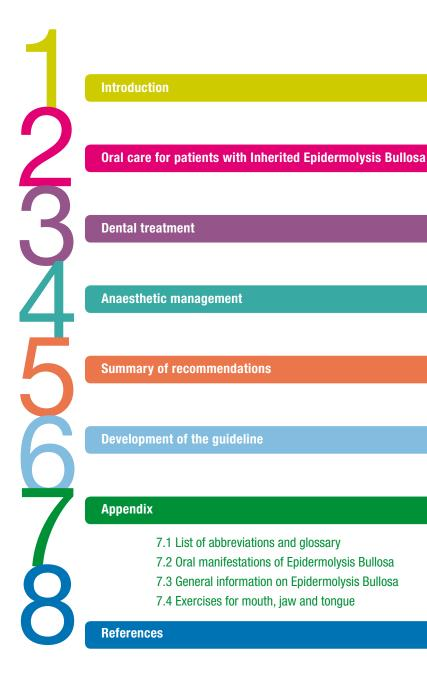



#### A message from the patient representative:

"Be guided by the professionals. Be brave, stay positive. Even if having dental treatment done is not nice – it might hurt and is uncomfortable – the final result will help you improve your quality of life."

Scott O'Sullivan October 2010

#### A message from a dentist:

It would be desirable if dentists could participate as part of the multidisciplinary health care team to establish oral health care preventive protocols early on. If dental treatment becomes necessary, it requires dedication and creativity to find unique treatment solutions for each patient. By improving oral health dentists can have a real impact on the patients' quality of life. Welcome to the team!

#### Dr. Reinhard Schilke

September 2011

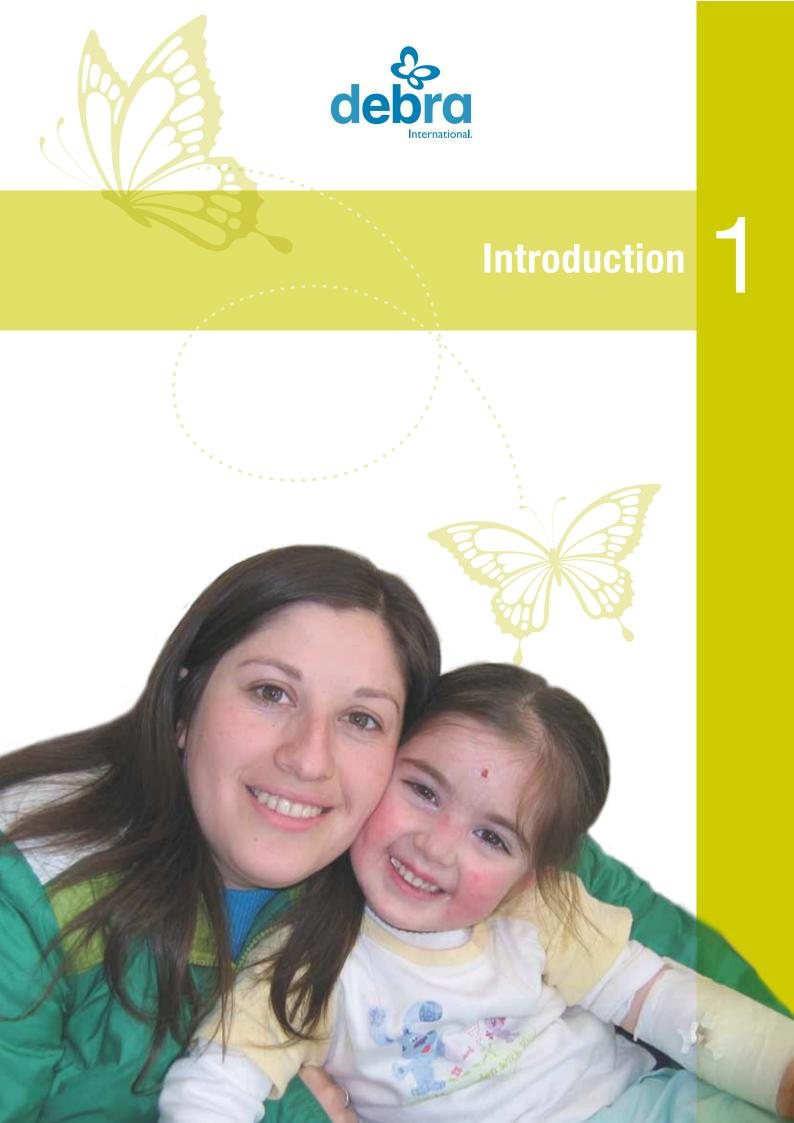

### Introduction

DEBRA International is a worldwide network of national groups working on behalf of those affected by the genetic skin blistering condition Epidermolysis Bullosa (EB).

EB is a rare disease with multiple oral manifestations, which requires a special approach from the dental point of view. Due to its low prevalence, many dentists have limited knowledge of the disease. The scientific literature regarding oral health care of people living with EB is relatively scarce. This makes it difficult for dentists with no experience treating people with EB to know how to approach them in a safe manner given all the special care these patients might needs.

As part of their vision for working to ensure access to the best quality support and medical care for people living with EB, DEBRA International entrusted the development of Clinical Guidelines to health care professionals with significant experience in EB around the world.

It became necessary to gather experts from different centres around the world to discuss the different treatment alternatives and to work towards establishing the best clinical practice guidelines. These guidelines contain the appropriate precautions that people with EB might require to receive optimal oral health care.

The present guidelines on dental care for people living with EB have been developed by an international team of dentists, using a standard methodology based on a systematic review of the currently available scientific evidence.

These guidelines contain a chapter on general information on dental care of patients with EB,

followed by a chapter explaining the precautions that should be taken into account when treating patients with each subtype of EB, as well as recommendations for dental treatment. The appendix includes a glossary, general information on EB, a description of its oral manifestations and an information sheet with oral exercises.

#### 1.1 Aim

To provide the users with information on the current best practices for managing the oral health care of people living with EB.

#### **1.2 Users**

Specialists in Paediatric Dentistry, Special Care Dentistry, Orthodontics, Oral and Maxillofacial Surgery, Rehabilitation and General Dental Practitioners, Dental hygienists, Paediatricians, Dermatologists, Dietitians, parents and those living with Inherited Epidermolysis Bullosa.

#### 1.3 Target Group

These guidelines can be applied to all patients diagnosed with Epidermolysis Bullosa. As such, the guideline considers information for all four major types of EB: EB Simplex, Junctional EB, Dystrophic EB and Kindler Syndrome.

# **1.4 Method Used for Formulating the Recommendation**

In order to formulate the recommendations, from the selected studies, the SIGN Guidelines were used.

1++	High quality meta-analyses, systematic reviews of RCTs, or RCTs with a very low risk of bias
1+	Well conducted meta-analyses, systematic reviews, or RCTs with a low risk of bias
1 -	Meta-analyses, systematic reviews, or RCTs with a high risk of bias
2++	High quality systematic reviews of case control or cohort studies High quality case control or cohort studies with a very low risk of confounding or bias and a high probability that the relationship is causal
2+	Well conducted case control or cohort studies with a low risk of confounding or bias and a moderate probability that the relationship is causal
2 -	Case control or cohort studies with a high risk of confounding or bias and a significant risk that the relationship is not causal
3	Non-analytic studies, eg case reports, case series
4	Expert opinion

#### LEVELS OF EVIDENCE

#### GRADES OF RECOMMENDATION

**Note:** The grade of recommendation relates to the strength of the evidence on which the recommendation is based. It does not reflect the clinical importance of the recommendation

Α	At least one meta-analysis, systematic review, or RCT rated as 1++, and directly applicable to the target population; or A body of evidence consisting principally of studies rated as 1+, directly applicable to the target population, and demonstrating overall consistency of results
В	B A body of evidence including studies rated as 2++, directly applicable to the target population, and demonstrating overall consistency of results; or Extrapolated evidence from studies rated as 1++ or 1+
С	C A body of evidence including studies rated as 2+, directly applicable to the target population and demonstrating overall consistency of results; or Extrapolated evidence from studies rated as 2++
D	Evidence level 3 or 4; or Extrapolated evidence from studies rated as 2+

#### **GOOD PRACTICE POINTS**



Recommended best practice based on the clinical experience of the guideline development group.

50 Guideline Developer's Handbook, NHS Scottish Intercollegiate Guidelines Network SIGN. Revised Edition January 2008





# Oral Care in EB 2





#### 2.1 Introduction

**D** A preventive protocol is today's dental management approach of choice.<sup>1-3</sup>

The approach to dental treatment for patients with Epidermolysis Bullosa (EB), in particular for those with the more severe types, has changed dramatically over the last 30 years. Crawford et al in 1976<sup>4</sup> considered extraction of all teeth to be the treatment of choice for patients with RDEB. Two decades later, in 1999, Wright<sup>5</sup> declared that it was possible to manage dental abnormalities successfully with a combination of anaesthetic and restorative techniques. Recently Skogedal et al<sup>2</sup> demonstrated that caries can be successfully prevented in patients with RDEB by continuous follow up aimed at dietary advice, oral hygiene habits, frequent professional cleaning and fluoride therapy.

# **2.2 Importance of oral preventive care and dental treatment**<sup>B</sup>

1) To prevent and treat pain and infection. This is important considering that patients with oral pain will reduce their nutritional intake.

2) To improve aesthetics and self-esteem.

3) A healthy dentition allows patients to improve their nutritional state,<sup>6</sup> as they will be able to chew better. Maintaining a functional dentition reduces the potential for oral and oesophageal soft tissue damage through more efficient mastication;<sup>7,8</sup> However, a nutritional consultation is important, as advice must be given on the nutritional content of the diet and the consistency of the food. 4) Improved phonetics when anterior teeth are restored, allowing for better positioning of the tongue.

5) Improved swallowing: doing mouth opening exercises strengthens the muscles and allows for better access for routine hygiene.

6) Maintaining a harmonious relationship between teeth stabilizes the occlusion for better function and esthetics, and allows better hygiene.

#### 2.3 Access to dental clinic



The clinic must be of easy access for patients using wheelchairs and walking frames.



Allow patients to accommodate on their own giving them enough time. Do not try to assist them if you are not aware of the areas where they have wounds.



If the patient has to travel a long distance to attend the specialist dentist in the EB unit, a shared care approach can be arranged with a local dentist, who can provide more regular preventative care.

Access to dental care can be a challenge for some patients. Even though in most developed countries it is guaranteed, it is still a privilege for many patients around the world.

There is a lack of knowledge about the disease in the dental profession<sup>9</sup> and other healthcare professionals. Dental care can by complicated by the fears of both the patient and the dentist.<sup>10</sup> Allow yourself plenty of time. Even the most simple procedures, such as an oral exam,

<sup>&</sup>lt;sup>A</sup>The oral manifestations of EB can be found in section 7.2, page 45.

<sup>&</sup>lt;sup>B</sup>This list was ordered according to the preferences of the patients and their representatives.





takes longer due to the limited access, discomfort or fear of developing blisters secondary to soft tissue manipulation.

#### 2.4 Early referral

Members of the multidisciplinary team should refer patients to the dentist before oral problems present; as early referral and close follow up are the key to keeping patients as healthy as possible from the oral point of view.



Patients with EB should be referred to the dentist for the first consultation at the age of 3 to 6 months. The first consultation should be aimed at:

**a.** Education of the parents and caregivers: Counselling on diet (including sugar free medications), oral hygiene routines, fluorides, technical aids and oral manifestations of EB. This preventative advice should be provided even before the teeth erupt.

**b.** Early diagnosis of enamel abnormalities such as those seen in Junctional EB (JEB). This is possible as soon as the first primary tooth erupts.

- c. Early diagnosis of incipient caries lesions.
- **d.** Early diagnosis of tooth crowding, mainly in Recessive Dystrophic EB (RDEB).

Patients with EB should be referred to a dentist as early as possible to identify any feature related to EB that needs special attention, for example generalized enamel hypoplasia.<sup>5,10-13</sup> This enables dentists to start preventive programmes and reduces the risk of developing dental diseases.<sup>14</sup> Many case reports have shown that patients visit the dentist only when they already have several carious lesions or pain.<sup>7,11,15,16</sup>

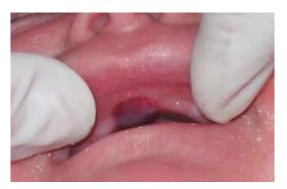

Image 1. Early diagnosis and education to parents on bullae management on a newborn with RDEB

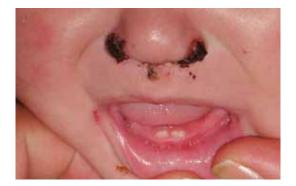

Image 2. Early diagnosis of Generalized Enamel Hypoplasia in JEB



Image 3. Early oral hygiene instruction



#### 2.5 Oral bullae and ulcerations

Although oral bullae, ulcers and erosions are the most common oral feature of EB, there is only one published study of a therapy for these oral lesions. Marini and Vecchiet in 2001<sup>17</sup> found that sucralfate suspension reduced the development and duration of oral mucosal blisters and ulcers, reduced the associated oral pain and improved plaque and gingival inflammation indices.<sup>17</sup>

#### **2.6 Preventative Strategies**

#### **ORAL HYGIENE:**

#### At home

Concern is expressed by some patients, parents and dentists regarding the use of tooth brushes and potential damage to the oral mucosa.



Tooth brushing **is possible in all patients with EB**, even in patients with the severe generalized RDEB subtype. The following suggestions can help determine the appropriate toothbrush for each patient:

- a. Small head 5,7,8,11,13
- **b.** Soft bristle<sup>5,8,11,13,18</sup>

**c.** Bristles can be further softened by soaking them in warm/hot water<sup>10,13</sup>

**d.** In patients with severe microstomia short bristles are indicated to access occlusal surfaces of molars. For this purpose bristles can be cut. If bristles are cut one needs to ensure that they remain soft and do not harm the tissue.

e. Special adaptations of the toothbrush handle can be advantageous for patients with manual dexterity problems due to pseudosyndactyly. **f.** Parents or caregivers are advised to assist children, to improve plaque removal and helping to reduce the risk of tissue damage.<sup>7</sup>

**g.** A manual toothbrush may be preferable to an electric brush.<sup>7</sup> (There is no evidence to support this statement. This reflects an author's opinion)

**h.** Special toothbrushes, for example Collis Curve (TM) toothbrush, might be a good option for patients with RDEB, but more research on its efficiency is needed.

i. Cotton buds (cotton swabs), disposable mini brushes, clean cotton cloth or gauze can be used to clean the teeth if a patient is temporarily not able to brush because the mouth is very sore.



Rinsing with water during the day, particularly after meals<sup>10,19</sup> also helps oral hygiene as it improves removing food debris or sugar deposits.



Disclosing solution or tablets to help identify dental plaque are a useful tool to help patients assess their effectiveness when brushing their teeth. They can be used by all patients with EB.

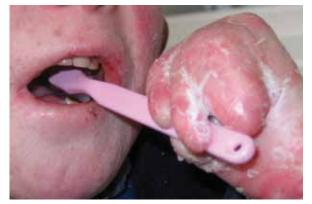

Image 4. Patient with RDEB and pseudosyndactyly performing oral hygiene



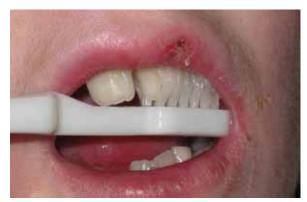

Image 5. Collis Curve (TM) toothbrush brushing the palatal and buccal sides of the tooth simultaneously.

#### **Professional hygiene**

Gentle and careful ultrasonic scaler and polish techniques can be used in all patients, including severe RDEB.<sup>11</sup> Haemorrhagic bulla can appear due to vibration on the mucosa. If this happens they should be drained.

#### **ADJUVANT THERAPIES**

#### Chlorhexidine



D

D

Chlorhexidine 0.12% has been widely advocated for oral disease prevention in patients with EB.<sup>5,7,10,11,16,19,20</sup> It has shown to be effective for candida while ineffective for caries control.

- A variety of application methods have been used, including mouthwashes, swabs, sprays, gels and topical varnish applications.
- An example of a preventative treatment protocols is: a rinse two times a day for 2 weeks every 3 months.
- Alcohol free formulations are advised in patients with oral lesions.<sup>8,10,11</sup>

#### Fluoride

- D Topical applications of high-dose fluoride varnish are suggested every 3 months in patients with high caries risk or at each dental visit.<sup>5,7,19</sup>
- **D** For children resident in non-fluoridated communities, the importance of daily fluoride supplements has been highlighted.<sup>10</sup>

Fluoride can also be prescribed as a gel preparation or mouth wash. Gel preparations can be applied with a toothbrush, in a custom made plastic tray<sup>10</sup> or with cotton rolls. Mouth wash formulations should be alcohol free in patients with oral lesions. These 0.05% and 0.2% fluoridated solutions can also be applied topically with a cotton bud on all teeth once a day.<sup>21</sup>

#### **DIETARY MODIFICATIONS:**

As indicated previously, the dietary habits / requirements of patients with EB may increase the risk of caries.



A dietary caries-prevention programme should be instigated at early age.<sup>16,18</sup>



It is essential that dentists and nutritionists collaborate on an appropriate programme

for each patient, as opposed to giving contradictory advice that may confuse patients and parents/guardians.



#### FISSURE SEALANTS AND OTHER AIDS:

D

Sealing fissures and fossae has been recommended, as oral hygiene and other preventive measures can be difficult to perform.<sup>10,13,22</sup> However, some clinical experts have apprehensions regarding this advice, as the technique is very sensitive and may not be an option for some patients due to limited cooperation, compromised access and difficult long term follow up.

Other remineralisation techniques, such as Recaldent (CPP-ACP), can also be used for the non-invasive management of early caries lesions in patients with EB.

#### 2.7 Microstomia

 $\checkmark$ 

Patients with severe generalized RDEB should perform daily exercises to improve/ maintain a good mouth opening. This can be performed, for example, during dressing changes.



Improving mouth opening also favours phonation and swallowing.



Performing exercises half an hour before dental treatment helps improving access.<sup>22</sup>

Limited mouth opening has been reported as the greatest clinical difficulty for providing dental treatment<sup>23,24</sup> as well as complicating intubation.<sup>25</sup> In this context the consulted literature provides no definitive solutions. Slight increments in the maximum oral aperture have been obtained with mechanical techniques. Four techniques have been described. In one patient resin plugs of progressively increasing calibre increased maximal mouth opening from 19 to 23 mm after 10 minutes of exercise, and to 30 mm at the end of a treatment session.<sup>22</sup> Unfortunately, this parameter returned to the initial values on discontinuing mechanical therapy.

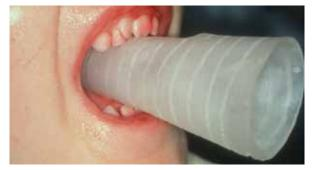

Image 6. Resin plug to improve mouth opening

Other suggestions include daily mouth opening stretching (See appendix 7.4), exercises with wooden spatulas,<sup>26</sup> or with devices such as a mouth trainer and threaded acrylic cone.

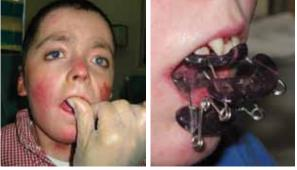

Image 7. Mouth opening exercises. Image 8. Mouthtrainer



Image 9. Threaded acrylic cones.



#### 2.8 Prescriptions

When prescribing medications in tablet form to patients with RDEB, it is important to consider that swallowing them could be difficult due to oesophageal stenosis or could cause oesophageal trauma. Therefore prescriptions should be in soluble or liquid form. If sugar-free preparations are not available, parents should be advised of the sugar content and advised ideally to brush or at least rinse the child's teeth with water directly after administration of the medication to reduce the risk of decay.

#### 2.9 Review appointments

Frequency of dental review should be scheduled on an individual basis according to the amount of plaque present and risk of caries. Every 3 to 6 months may be sufficient for some patients, for others monthly appointments may be necessary.<sup>3,5,15,22,27</sup> The review sessions should be aimed at:<sup>3,7,15,19,22</sup>

- a. Caries prevention / early diagnosis
- b. Professional plaque removal
- **c.** Topical fluoride application
- d. Dietary advice
- e. Review progress or deterioration of patient's oral condition

D

D

As the predisposition to develop intraoral squamous cell carcinoma (OSSC) increases with age cancer screening must be considered a very important aspect of the review appointment in patients with RDEB from the second decade.<sup>19,28</sup>



Any unusual ulcer or white or red patches should be biopsied to ensure that these do not represent precancer or cancer in the mouth.

Frequent recall visits have shown to be useful to maintain dental health in patients EB.<sup>6,7,15</sup> There are examples of patients who previously had extensive carious teeth who remained caries free when attending frequent review appointments.<sup>6,7</sup> On the other hand, clinical cases have been reported showing that patients that failed to attend the review visits developed several caries within 2 years, despite a preventive programme being explained.<sup>11,16</sup>

As many patients have to commute long distances, review appointments should be scheduled together with other health care appointments. A shared care approach can be considered.

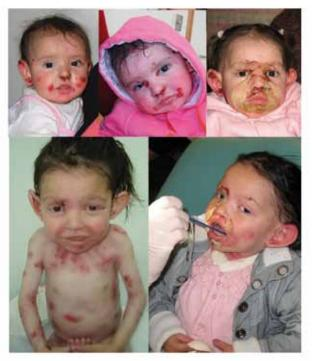

Image 10. Frequent preventive follow up appointments in a patient with JEB and generalized enamel hypoplasia





# 3 Dental Treatment



#### 3.1 Treatment modifications and precautions:

Even though patients with milder oral involvement do not require many treatment modifications, a careful approach benefits every patient. Patients with the severe generalized RDEB subtype of EB require the most specific precautions during treatment to minimize soft tissue damage.

#### 3.1.1 EB simplex (EBS):



Most authors agree that routine dental treatment can be provided.5,22,29

Clinicians should ask about history of mucosal fragility since manipulation can precipitate lesions in mildly affected patients.<sup>5</sup> Although this has never happened to the members of the expert consensus; we recognize that EB is very diverse and that it could happen.

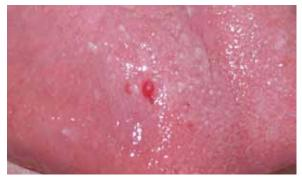

Image 11. Small blister on the tongue of a patient with EBS

#### 3.1.2 Junctional EB (JEB):

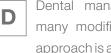

Dental management does not require many modifications;<sup>4</sup> however a careful approach is advised as tissue manipulation can produce oral ulceration.



This group requires an aggressive preventive programme and frequent visits to the dentist as they present with generalized enamel hypoplasia, leading to an increased risk of cavities and severe attrition.

Mucosal and skin fragility varies considerably between subtypes of JEB patients, and the avoidance of adhesive contact with the skin and careful manipulation is always advised. Following the suggestions listed in section 3.1.4 Recessive **DEB** can be of help for these patients as well.

This group of patients will require a special dental rehabilitation plan, as they present with generalized enamel hypoplasia.

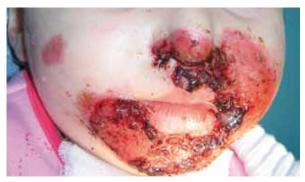

Image 12. Two year old patient with JEB and severe perioral granulation tissue.

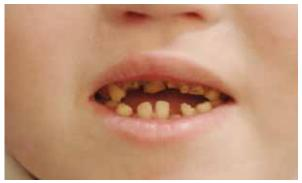

Image 13. Five year old patient with JEB and no perioral lesion.



#### 3.1.3 Dominant DEB (DDEB):

**D** Patients with DDEB are able to receive routine dental treatment with little or no modifications.<sup>28</sup> Nevertheless, a careful approach is still advised as tissue manipulation can produce oral ulceration.

There is a report of a patient who has been wearing dentures for several years without difficulties.<sup>4</sup>

#### **3.1.4 Recessive DEB (RDEB):**

Patients with the severe generalized RDEB subtype of EB require several treatment modifications and a careful approach to avoid as much tissue damage as possible. Management of these patients ideally requires a well organized multidisciplinary team approach<sup>27,30</sup> with good communication involving case discussion.

#### 1. Lubrication

D

Lips should always be lubricated with Vaseline®/petrolatum or other appropriate lubricants before any procedure is performed to reduce adherence, shearing forces that lead to tissues separation, and lesions formation.<sup>1,5,18,27,31</sup>

There have been reports suggesting the lubrication of the buccal mucosa and instruments as well, but the consensus group believes this does not benefit the patient and makes treatment more difficult.

In the operating room a water-soluble lubricant should be used instead of petrolatum because it is not flammable.

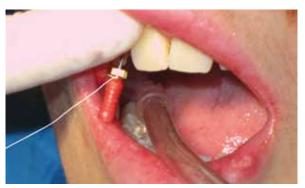

Image 14. Suction tip leaned on tooth surface to avoid mucosal sloughing

#### 2. Suction tip

D

Bullae formation or epithelial sloughing can occur upon contact with the suction tip.<sup>1</sup> It is suggested to lean the suction tip or saliva ejector upon hard tissue, i.e. on occlusal tooth surface or on a wet cotton roll.<sup>32</sup>



Avoid use of high vacuum suction as this could cause sloughing of extensive areas of tissue.

#### 3. Bullae



Blood or fluid-filled bullae that occur during treatment should be drained with a sterile needle or by a cut with scissors to avoid lesion expansion due to fluid pressure.<sup>13,22,23,33</sup>

#### 4. Pressure



Extreme care of fragile tissues is important. To handle tissues, a little pressure (compressive forces) can be applied, but no sliding movements (lateral traction or other shear forces) should be used, as these can cause tissue sloughing.<sup>5,11,23</sup>



#### 5. Air syringe

Can be used but should be managed carefully.<sup>11</sup> Air filled bullae can occur. If this happens they have to be drained.

#### 6. Instruments



D

Due to limited access it is easier to use paediatric size instruments.<sup>13</sup>

A laryngeal mirror can also be helpful in patients with severe microstomia. Flat malleable retractors are useful for separating the cheeks, as they spread force over larger area and can protect tissue if having to prepare a tooth for restorative treatment. They come in various widths and are typically available in hospital operating rooms.

#### 7. Isolation

Relative isolation: When using cotton rolls it is advised to lubricate them with Vaseline® / petrolatum or other aqueous products for intra-oral lubrication before placing them inside the mouth. When removing them they must be soaked with water.



Consider reducing the size of the cotton rolls so they can fit in limited spaces.



Complete isolation: Rubber dam can be used with or without clamps, aided with wooden wedges. Use with caution as the placement and position of the clamp and the rubber dam against the lip and cheeks can cause blisters.

#### 8. Visual access

In severe microstomia it is easier to separate the lip using the handle of the mirror instead of the mirror itself, or flat malleable retractors as explained before.



When possible, consider use of head light.

#### 9. End of session

At the end of every clinical session it is important to check for fluid filled blisters and drain them. It is also important to check and remove any remnants of dental materials in the sublingual space or vestibule, as the patients have ankyloglossia and can not clear the mouth easily. This can be done with a wet cotton roll.

#### 3.1.5 Kindler Syndrome:

D

A careful approach is advised, as mucosal sloughing can form following dental treatment such as scaling.34

The scarce literature available suggests periodontal health as main area of concern for dental therapy.<sup>34,35</sup>

#### **3.2 Dental radiographs:**



In patients with EBS, JEB, DDEB and Kindler Syndrome all diagnostic techniques can be used with no or little technique modification.

D	

In patients with severe generalized RDEB periapical technique has been proven to be extremely difficult -especially in the posterior area- due to microstomia, ankyloglossia and scarring of the



sublingual area. Orthopantomography (panoramic) is the radiograph of choice.<sup>32</sup>



Other techniques that can also be helpful and diagnostic are:

- Bitewings using small films.
- Some digital panoramic radiographs have extraoral bitewings capabilities making them a good option for patients with limited access.
- As an alternative an occlusal technique can also be used for anterior teeth or lateral oblique for mandibular posterior teeth.

If periapical radiographs are required in RDEB, care must be taken not to damage the mucosa.<sup>11</sup> Lubrication of the film packet has been advised to avoid tissue damage.<sup>36</sup>

#### 3.3 Restorations

Restorative treatment can be difficult in patients with RDEB due to microstomia, soft-tissue fragility, and complex anaesthetic management.<sup>37</sup>



D

There are no contraindications to the use of conventional dental materials.<sup>5,38</sup>



The restorative material to be used will depend on the possibility of achieving isolation, caries risk and cultural and economic factors. The use of stainless steel crowns should be considered.



The ART technique can be used in difficult or special circumstances.



Restorations and dentures should be carefully adapted and highly polished to lessen the risk of iatrogenic oral mucosal blisters and ulcers.<sup>18</sup>



latrogenic blisters can develop after treatment even if all precautions are in place.<sup>22</sup>

D

Soft tissue lesions resulting from restorative treatment typically heal in one to two weeks and require no specific treatment.<sup>32</sup>



If required, analgesics can be prescribed.

#### **3.4 Endodontics**



Root canal treatment (endodontic treatment) can be performed in all patients, unless there is no access due to limited mouth opening.<sup>32</sup>



In patients with severe microstomia access to the pulp chamber might need to be modified. For example anterior teeth might need vestibular access.



For determining root canal working length in patients with RDEB and severe microstomia it is best to use electronic apex locators or, if unavailable, a panoramic radiograph (as periapical radiographs are difficult to take).

Concern has been raised regarding the use of hypochlorite when isolation is not ideal. The experience of the working group is that there are no major problems using this agent.



#### 3.5 Impression taking



Although there are no reports of any adverse events (i.e. mucosal damage), impressions should be taken with special care in RDEB.<sup>32,39,40</sup>



All type of impression material can be used.

D

Microstomia can be a real challenge. As an alternative to stock impression trays, specially cut topical gel application trays and custom made acrylic trays have been proposed.<sup>18</sup> Another alternative is to do a first impression with hard (putty) silicone and to use this as a tray adding light body silicone on a second step.

If the cervical margin is subgingival, a gingivectomy may be needed. For information on this matter consult **section 3.8.2 Gingivectomy.** 

D Computer generated stereolitographic template can be a non-invasive harmless impression solution for surgical and prosthodontic implant planning and placement in RDEB.<sup>24</sup>

#### 3.6 Oral rehabilitation

Oral rehabilitation can be fixed or removable depending on the health system and financial possibilities.



Whenever possible, fixed rehabilitation is advised.

#### A. Fixed rehabilitation



The use of stainless steel crowns has been reported as a successful approach in children with RDEB and JEB.<sup>4,5,22,41</sup>

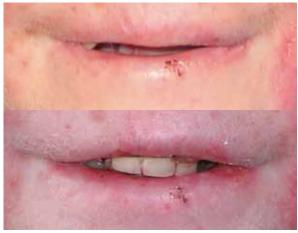

Image 15. Before and after fixed crown restoration

D Successful oral rehabilitation with fixed bridges has been reported in several patients with severe generalized RDEB,<sup>11,18</sup> improving aesthetics, oral function and enhancing patients' confidence.<sup>18</sup>



In cases with generalized enamel hypoplasia, restoration of the entire dentition with full crowns may be necessary.

This treatment has to be planned carefully and discussed with the parents and the patient, as it may consist of several stages until full permanent dentition has been established and restored.<sup>33,42</sup>

#### **B.** Removable dentures

The tolerance to bear tissue-supported dentures depends on the degree of mucosal fragility of each EB subtype and patient.



Reports of patients successfully tolerating these types of dentures include patients with EBS, JEB, DDEB, and pretibial RDEB.<sup>4,22,43,44</sup>



Few patients with RDEB can bear dentures if the buccal margins are adapted and the retainers are flat.





Overdentures have been described as a practical, economic, non-surgical treatment option for patients with JEB and generalized hypoplastic enamel who present with failure of eruption.<sup>43</sup> Careful follow up is needed due to the high risk of caries.

#### C. Implant rehabilitation

С

D

Fixed prostheses are the rehabilitation technique of choice.<sup>31,39</sup>

Short dental arch rehabilitation scheme is advised.<sup>39,40</sup>

A variety of implant supported prostheses can be considered for complete denture rehabilitation, such as fixed bridges or overdentures.<sup>31,39,40</sup> The level of satisfaction after implant therapy in one series was slightly higher in the fixed prosthesis group (n=3 mean 9.6) than in the overdenture group (n=3, mean 8.8). Oral mucosal ulcerations were observed in areas in contact with overdentures, while in patients with fixed dentures the tissues appeared healthier.<sup>31</sup> Limited mouth opening, limited posterior space and oral hygiene difficulties may make it necessary to use a short dental arch rehabilitation scheme.<sup>39,40</sup>

#### 3.7 Periodontal treatment

Periodontal treatment can be performed in all patients with EB. Special care must be taken in patients with RDEB, as there might be substantial bleeding during the procedure. <sup>11,32</sup>

#### 3.8 Oral Surgery

#### 3.8.1 Suturing

D

There has been debate in the literature about the feasibility of suturing after oral surgery in patients with EB.<sup>7,9,23,27,41,45</sup>



Sutures can be used safely in all patients with EB, but need careful placement.

#### 3.8.2 Gingivectomy

Gingivectomy using a laser or electric scalpel is the technique of choice. In patients with Kindler Syndrome this technique may be needed to remove hyperplasic gingival papillae.

#### 3.8.3 Vestibuloplasty

Severe obliteration of the vestibule can cause difficulty in eating,<sup>46</sup> performing oral hygiene, <sup>46</sup> providing dental treatment and reduces food clearance due to reduced mobility.

Periodontal plastic surgery and vestibuloplasty to deepen the vestibule or to restore the alveolar ridge height has been reported in two patients with dominant dystrophic EB (DDEB).<sup>46,47</sup> The consensus of experts has limited but positive experience on this kind of surgery in patients with RDEB. This surgery is recommended when required, i.e. when the obliteration affects the patient's quality of life or oral function.



Inserting a soft acrylic stent extending to the newly established vestibule avoids fusion of the connective tissue layers and allows time for epithelium migration on both surfaces. <sup>47</sup>

#### 3.8.4 Biopsy



Biopsies of oral tissues may be required when a Squamous Cell Carcinoma (SCC) is suspected.



#### 3.8.5 Surgical Extractions

Contemporary oral health care is targeted at prevention of oral disease, but some patients still require extractions due to severe caries or the need for orthodontic care that involves severe dental crowding. Surgical/difficult extractions should be performed by an oral surgeon.



When planning surgical extractions, especially if multiple extractions are needed, it is advisable to consult the patient's physician as profound anaemia could complicate the dental surgery.<sup>30</sup>

D

For multiple extractions it has been suggested to extract first the anterior teeth (i.e. from premolar to premolar) and then the molars to allow optimal access.<sup>30</sup>



An atraumatic technique should be used, making firm and safe mucosal incisions to prevent bullae formation.<sup>10,23</sup>



Haemostasis can be achieved with gentle pressure using gauze packs.<sup>9,41</sup> These should be wet to avoid tissue adherence.

Some authors have reported the extraction of healthy third or even second permanent molars in patients with severe generalized RDEB to improve or facilitate oral hygiene.<sup>2,48</sup> There is controversy among different authors about this intervention. Severe tooth crowding,<sup>12,22,49</sup> reduced alveolar arches secondary to growth retardation<sup>8,50</sup> and severe microstomia<sup>1,7,22,23,31,45,51,52</sup> are described in patients with severe generalized RDEB; which would justify preventive extractions. However, nowadays most patients receive dietetic advice which optimises nutrition and growth. They receive orthodontic treatment (serial extractions) and are

advised on exercises to improve microstomia. Therefore, preventive extractions of permanent molars need to be assessed very carefully on an individual basis.

#### **Perioperative complications**

Despite attempts to use as gentle manipulation as possible and all the special precautions, mucosal sloughing and blister formation has been reported after almost every surgical extraction in patients with severe RDEB.<sup>1,9,22,30,41</sup> Blisters can arise at the angles of the mouth, lips, vestibule, tongue and any sites of manipulation; some measuring up to 4cm by 3cm.<sup>1,30</sup> In some instances they might only be noticed by the patient or carer only on the second postoperative day.<sup>9</sup>

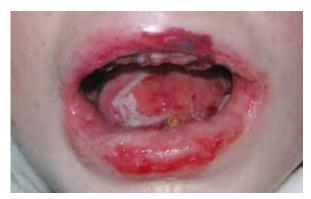

Image 16. Bullae, ulcers and mucosal sloughing after surgical extractions.

#### **Postoperative complications**

Despite the potential for extensive mucosal damage during surgery, postoperative complications are rare.<sup>9,30,53</sup> Healing of the oral tissues occurs gradually after one to 2 weeks.<sup>16,21,41</sup> Healing of the alveolar sockets seems to be uneventful.<sup>6,9</sup> Nevertheless, there is a suggestion that scarring of the oral commissure can be accentuated after surgery.<sup>1,9</sup> The use of postoperative antibiotics will depend on each individual case.



#### 3.8.6 Osseointegrated implants

## D

To avoid destruction of the atrophic residual alveolar ridges of the maxilla an osteotome technique is advised.<sup>23,31</sup>

D

Surgical management can be complicated by bleeding and bullae.<sup>23,31,54</sup>

**D** When needed, bone grafts can be placed simultaneously with implants to reduce the number of surgical interventions and therefore mucosal / skin damage. <sup>54</sup>

Successful rehabilitation using dental implants has been reported in patients with generalized RDEB, non-Herlitz JEB and RDEB-I.<sup>5,23,31,55</sup> The most extensive report encompasses 38 dental implants with a success rate of 97.9% with a follow-up of 1 to 9 years (average 5.5). Periimplant mucosa remained in good condition in all patients.<sup>24,31,54</sup> It has been reported that after rehabilitation patients improved their ability to chew, swallow and their quality of life.<sup>23,31,39,40</sup> Block and particulate allograft and autografts have been used successfully in patients with RDEB.<sup>54</sup> For information on stereolitography see **section 3.5 Impression taking**.

These results are encouraging and dental implants seem a possible solution for edentulous patients with EB and mucosal fragility. It is important to note, however, that patients with RDEB and JEB have been shown to have lower bone mineral density scores.<sup>56</sup> There has been clinical evidence of bone atrophy during implant surgery as well.<sup>23,31,40</sup>

When planning this type of rehabilitation, advice from the medical team should be sought, as extensive surgery might need to be delayed or discouraged due to concomitant pathology as for example severe anaemia or poor prognosis SCC.

#### 3.9 Orthodontics

Orthodontic treatment typically only requires minor modifications in patients with EBS, JEB and DDEB.<sup>5</sup> Patients with Dowling-Meara, however, can have more mucosal fragility requiring the precautions indicated below.



D

For patients with RDEB we strongly recommend serial extractions to prevent dental crowding, as this contributes to high caries risk and periodontal disease.

**a.** The aim of orthodontics in RDEB should be to obtain tooth alignment.

**b.** Serial extractions should be performed at the appropriate stage of dental development.

**c.** A risk-benefit analysis should be performed on an individual basis to avoid the need for repeated general anaesthetic for serial extractions. These procedures should ideally be done with behavioural management techniques and local anaesthesia.

In patients with RDEB it is possible to achieve tooth movement using fixed orthodontics, such as to: (1) to correct a one tooth cross bite, (2) to close diastema and (3) to align the anterior teeth.

A tooth borne removable appliance may also be possible, for example inclined, anterior bite plane to correct a cross-bite.



To prevent lesions on the soft tissues orthodontic wax / relief wax can be applied on the brackets.<sup>48</sup>





# Anaesthetic Management



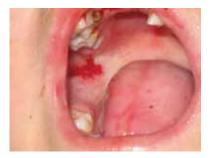

Image 17. Bulla on the site of local infiltration even though all precautions where followed.

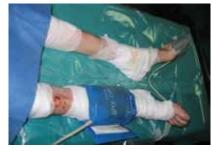

Image 19. Toe protected with Jelonet ® before placing pulse oximeter. Leg protected with bandages and cotton before placing blood pressure cuff.

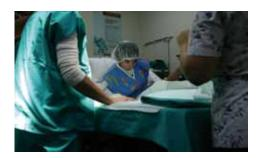

Image 18. Patients should place themselves on the operating table if possible to avoid damage while transferring.

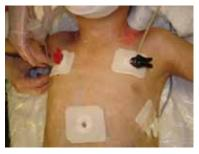

Image 20. Adhesive part of the electrocardiogram electrode was removed allowing only the lubricated central portion to contact the skin. The electrode was secured with a non adhesive dressing (Mepilex ®).

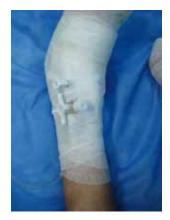

Image 21. Intravenous line securely wrapped with bandages. Gauze was placed between the skin and the intravenous hub.

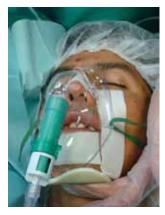

Image 22. Face protected with Mepilex ® to avoid trauma from the face mask and dentist's hands. The chin is also covered to allow for safe manipulation for the anaesthetist.

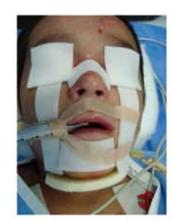

Image 23. Endotracheal tube secured with a special tape with a silicon contact layer (Mepitac®).

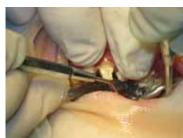

Image 24. Limited mouth opening (microstomia) complicating dental treatment, even under general anaesthesia. Of note the face is protected with Mepilex ®.

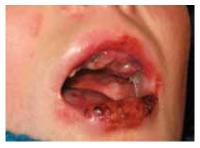

Image 25. Eroded areas are healing after extensive surgery under general anaesthesia (5 days after surgery). Mucosa sloughing occurred even though manipulation was very gentle and all special precautions were followed



## Anaesthetic Management

All kinds of dental treatment for patients with EB can be provided under local anaesthesia, conscious sedation or general anaesthesia. The decision on which type of anaesthetic management approach to choose must be agreed between the patient and the dentist based on the risks, advantages and disadvantages of each technique, as well as the availability of specialized services. It is important to highlight that conscious sedation should not be performed in-office on patients with potential for compromised airway or difficult intubation.

For patients with mild forms of EB and for small, atraumatic procedures using local anaesthesia is the technique of choice. General anaesthesia can be indicated for some extensive procedures in patients with severe forms of EB, but the support of an experienced team is crucial.

#### 4.1 Local anaesthesia



D

Topical anaesthesia in gel form can be used normally.

To avoid blister formation, the anaesthetic solution must be injected deeply into the tissues and at a slow rate, in order to avoid the liquid causing mechanical separation of the tissue.<sup>5,23,31</sup>



latrogenic blisters may develop following local anaesthesia injection.<sup>6,11,18,21-23,57</sup> If this happens the lesions have to be drained.



Postoperative instruction must highlight that the patients should not bite, rub or traumatize their lip while under the effect of local anaesthesia. The main benefits of local anaesthesia are that it maintains airway patency and provides prolonged postoperative pain relief. Examples of successful treatments provided under local anaesthesia include multiple extractions, implants, root canal treatment and restorations.<sup>6,16,23</sup>

Some clinical experts suggest that less mucosal damage is produced when patients are treated under local anaesthesia when compared to general anaesthesia.

#### 4.2 General Anaesthesia<sup>c</sup>



When planning a procedure under general anaesthesia, the patient's MD / GP should be consulted.<sup>13</sup>

The availability of an anaesthetic team with experience in EB is crucial. If this is not available the use of local anaesthesia should be considered.

Treatment under general anaesthesia allows the provision of extensive reconstructive dental treatment and multiple extractions regardless of the severity of soft tissue fragility and microstomia present.<sup>5,7</sup> However, the fact that the patient will be asleep does not mean that the procedure will be easy to perform. Patients with severe fragility will still develop intra-operative generalized mucosal sloughing secondary to retraction and minor trauma of the procedure itself.<sup>1,7,36</sup> Oral surgery and restorative procedures can be combined with other surgical procedures, as for example oesophageal dilatation.<sup>1</sup> As stated previously, a water-soluble lubricant should be used instead of petrolatum in the operating room because it is not flammable.

<sup>&</sup>lt;sup>c</sup> Basic information on special considerations for managing and monitoring patients with EB in the operating room is described in section 7.3.3.





# Summary of Recomendations 5





## **Summary of Recommendations**



A preventive protocol is today's dental management approach of choice <sup>1,2</sup>

#### Early referral



Patients with EB should be referred to the dentist for the first consultation at the age of 3 to 6 months.

#### **Oral Hygiene**



Tooth brushing is possible in all patients with EB, even in patients with the severe generalized RDEB subtype. The following suggestions can help determine the appropriate toothbrush for each patient:

- a. Small head 5,7,8,11,13
- **b.** Soft bristle 5,8,11,13,18

**c.** Bristles can be further softened by soaking them in warm/hot water <sup>10,13</sup>

**d.** In patients with severe microstomia short bristles are indicated to access occlusal surfaces of molars. For this purpose bristles can be cut.

**e.** Parents or caregivers are advised to assist children, to improve plaque removal and helping to reduce the risk of tissue damage <sup>7</sup>

#### **Professional hygiene**



Gentle and careful ultrasonic scaler and polish techniques can be used in all patients, including severe RDEB.<sup>11</sup>

#### Fluoride



Topical applications of high-dose fluoride varnish are suggested every 3 months in patients with high caries risk or at each dental visit <sup>5,7,19</sup>



For children resident in non-fluoridated communities, the use of daily fluoride supplements has been suggested.<sup>10</sup>

#### **Dietary modifications:**



A dietary caries-prevention programme should be instigated at early age <sup>16,18</sup>

It is essential that dentists and nutritionists

collaborate on an appropriate programme for each patient, as opposed to giving contradictory advice that may confuse patients and parents/guardians.

#### Microstomia



Patients with severe generalized RDEB should perform daily exercises to improve/ maintain a good mouth opening. This can be performed, for example, during dressing changes.

#### Prescriptions



When prescribing drugs to patients with RDEB it is important to consider that they often present oesophageal stenosis. Therefore, prescriptions should be in liquid form, i.e. soluble painkillers (analgesics), ideally a sugar free form.

#### **Review appointments**



D

Frequency of dental review should be scheduled according to the risk of caries every 3 months to 6 months.<sup>5,15,22,27</sup>

As the predisposition to develop intraoral carcinoma (SSC) increases with age

cancer screening must be considered a very important aspect of the review appointment in patients with RDEB from the second decade.<sup>19,28</sup>

#### **Treatment modifications - precautions:** EB SIMPLEX (EBS):



Routine dental treatment can be provided 5,22,29



#### JUNCTIONAL EB (JEB):

D
---

Dental management does not require many modifications;<sup>4</sup> however a careful approach is advised as tissue manipulation can produce oral ulceration.



This group requires an aggressive preventive programme and frequent visits to the dentist as they present generalized enamel hypoplasia, leading to an increased risk for cavities and severe attrition.

#### DOMINANT DEB (DDEB):



Patients with DDEB are able to receive routine dental treatment with little or no modifications <sup>28</sup>

#### **RECESSIVE DEB (RDEB):**

Patients with the severe generalized RDEB subtype of EB require several treatment modifications and a careful approach to avoid as much tissue damage as possible. Management of these patients ideally requires a well organized multidisciplinary team approach <sup>27,30</sup> with good communication involving case discussion.

#### 1. Lubrication



Lips should always be lubricated with Vaseline® / petrolatum or other appropriate lubricant before any procedure is performed to reduce adherence and lesions formation. <sup>1,5,18,27,31</sup>

#### 2. Suction tip



Bullae formation or epithelium sloughing can occur upon contact with the suction tip.<sup>1</sup> It is suggested to lean the suction tip or saliva ejector upon hard tissue, i.e. on the tooth surface. High vacuum suction should be avoided.

#### 3. Bullae



Blood or fluid-filled bullae that occur during treatment have to be drained with a sterile needle or by a cut with scissors to avoid lesion expansion due to fluid pressure.<sup>13,22,23,33</sup>

#### 4. Pressure



Extreme care of fragile tissues is important. To handle tissues, a little pressure (compressive forces) can be applied, but no sliding movements (lateral traction or other shear forces) should be used, as these can cause tissue sloughing.<sup>5,11,23</sup>

#### 5. End of session



At the end of every clinical session it is important to check for fluid filled blisters and drain them. It is also important to check if there are remnants of dental materials.

#### **KINDLER SYNDROME:**



A careful approach is advised, as mucosal sloughing can form following dental treatment.<sup>34</sup>

#### **Dental radiographs:**



In patients with severe generalized RDEB periapical technique is difficult in the posterior area due to microstomia, ankyloglossia and scarring of the sublingual area. Orthopantomography (panoramic) is the investigation of choice. Other alternatives are: small films bitewings, extraoral bitewings capabilities in panoramic radiographs (if equipment is available) and occlusal or lateral oblique techniques.



#### Restorations



D

There are no contraindications to the use of conventional dental materials. <sup>5,38</sup>

Restorations and dentures should be carefully adapted and highly polished to lessen the risk of iatrogenic oral mucosal blisters and ulcers. <sup>18</sup>

#### Endodontics



Root canal treatment (endodontic treatment) can be performed in all patients, unless there is no access due to limited mouth opening.<sup>32</sup>

#### **Oral rehabilitation**



Whenever possible, fixed rehabilitation is advised.

In cases with generalized enamel hypoplasia restoration of the entire dentition with full crowns may be necessary.

#### Suturing



Sutures can be used safely in all patients with EB, but need careful placement.

#### Surgical Extractions



When planning surgical extractions, especially if multiple extractions are needed, it is advisable to consult the patient's physician as profound anaemia could complicate the dental surgery.<sup>30</sup>

#### **Osseointegrated implants**



To avoid destruction of the atrophic residual alveolar ridges of the maxilla an osteotome technique is advised. <sup>23,31</sup>

#### Orthodontics



For patients with RDEB we strongly recommend serial extractions to prevent dental crowding, as this contributes to high caries risk and periodontal disease.

#### Anaesthetic management:

All kinds of dental treatment for patients with EB can be provided under local anaesthesia, conscious sedation or general anaesthesia. The decision on which type of analgesia to choose will have to be agreed between the patient and the dentist based on the advantages and disadvantages of each technique, as well as the availability of specialized services. It is important to highlight that conscious sedation should not be perform in-office on patients with potential for compromised airway or difficult intubation.

#### Local anaesthesia



To avoid blister formation, the anaesthetic solution should be injected deeply into the tissues and at a slow rate, in order to avoid the liquid causing mechanical separation of the tissue.<sup>5,23,31</sup>

#### **General Anaesthesia**



When planning a procedure under general anaesthesia, the patient's MD / GP should be consulted.<sup>13</sup>

The availability of an anaesthetic team with experience in EB is crucial. If this is not available the use of local anaesthesia should be considered.



# Development of the Guideline 6



Development of the Guideline

# 6.1 The Guideline development group

## 6.1.1 Clinical Experts

Prof. Dr. Susanne Krämer	Lecturer in Paediatric Dentistry, Universidad de Chile. MSc Special Needs Dentistry, UCL Eastman Dental Institute, London , UK Dentist, DEBRA Chile.
Dr. María Concepción Serrano	Médico Estomatólogo, Universidad de Murcia. Doctora en Medicina y Cirugía Universidad de Valencia. Postgrado en Pacientes Especiales, Universidad de Valencia. Práctica privada en Valencia.
Prof. Dr. Gisela Zillmann	Head of Paediatric Dentistry Department, Universidad de Chile. Dentist, DEBRA Chile.
Dr. Pablo Gálvez	Dentist, DEBRA Chile.
6.1.2 Patient Representatives	
Mr. John Dart (UK)	Chief Operating Officer. DEBRA International, UK.
Scott O'Sullivan (UK)	Patient representative, UK.
6.1.3 Methodologists	
Prof. Dr. Julio Villanueva	MBA in Health Maxillofacial Surgeon Evidence based Dentistry Unit, Universidad de Chile. Maxillofacial Surgery Department, Universidad de Chile.
Dr. Ignacio Araya	Department of Oral and Maxillofacial Surgery, Evidence based Dentistry Unit, Universidad de Chile
Dr. Romina Brignardello-Petersen	MSc Candidate, Clinical Epidemiology and Health Care Research, University of Toronto Evidence based Dentistry Unit, Universidad de Chile
Dr. Alonso Carrasco-Labra	MSc Candidate. Health Research Methodology, Clinical Epidemiology. McMaster University, Canada Evidence based Dentistry Unit, Universidad de Chile
Prof. Dr. Marco Cornejo	MSc in Public Health. Universitat Pompeu Fabra, Barcelona, Spain. PhD Candidate in Biomedicine. Universitat Pompeu Fabra. Evidence based Dentistry Unit, Universidad de Chile
Sr. Patricio Oliva	MSc in Epidemiology and MSc in Social Sciences, Universidad del Desarrollo, Concepción, Chile.
Dr. Nicolás Yanine	MSc Candidate, Universidad Complutense de Madrid Evidence based Dentistry Unit, Universidad de Chile



#### **6.2 Conflict of Interest**

None of the authors declared conflict of interest.

#### 6.3 Funding for Guide Development

The Guideline was funded by a grant from DEBRA UK.

#### 6.4 Updating Procedure

The guideline will be updated every two years after its first version. If new relevant evidence is detected before the update, the information will be published on the web site http://www.debra-international.org/.

The team in charge of this update will be formed by Dr. Susanne Krämer and Dr. Julio Villanueva in 2013

#### 6.5 Methodology

#### 6.5.1 Systematic Literature Searching

#### Literature Sources

The literature search ranged from 1970 to November 2010. Consulted sources included the electronic databases MEDLINE (1970 to November 2010), EMBASE (1980 to November 2010), CINAHL (1980 to November 2010), The Cochrane Library (2010), DARE (2010), and the Cochrane controlled trials register (CENTRAL) (2010). In addition, hand-searching journals, reviewing conference proceedings and other guidelines sources such as The US National Guideline Clearinghouse and The German Guidelines Clearinghouse were carried out.

Dissertations, conference proceedings, technical reports, and other unpublished documents that meet the selection criteria were also included. The reference lists of all papers for relevant citations were reviewed. When all the relevant studies were identified, they were sent to the experts to review for completeness.

#### **Selection Criteria of the Articles**

Primary or secondary articles in which the main topic is dental care (diagnosis, and/or treatment and/or prognosis) in patients with Epidermolysis Bullosa. Articles in English, Spanish, French, German and Italian. Between 1970 and 2010

#### **Search Strategy**

To identify studies for this review, detailed search

strategies were developed for each database. These were based on the search strategy developed for MEDLINE, but revised appropriately for each database. The search strategy used a combination of controlled vocabulary and free text terms based on:

#1 (Epidermolysis Bullosa):ti, ab, kw

#2 MeSH descriptor Epidermolysis Bullosa explode all trees
#3 (Dentistry): ti, ab, kw
#4 MeSH descriptor Oral Health explode all trees
#5 (Mouth Disease MeSH term)
#6 (Mouth Disease): ti, ab, kw
#7 (Mouth Rehabilitation MeSH term)
#8 (#1 AND #3)
#9 (#2 OR #3)
#10 (#1 AND #4)
#11 (#1 AND #4)
#11 (#1 AND #5)
#12 (#2 AND (#5 OR #7))
# 13 (#1 AND (#4 OR #6 OR #7))
#14 (#8 AND #6)

With the aim of seeking specifically for Randomized Controlled Trials and Epidermolysis Bullosa, the search terms described above were combined with the following terms:

- 1. Randomized controlled trial.pt.
- 2. Controlled clinical trial.pt.
- 3. Randomized controlled trials.sh.
- 4. Random allocation.sh.
- 5. Double blind method.sh.
- 6. Single-blind method.sh.
- 7. or/1-6
- 8. Animal/not human/
- 9. 7 not 8
- 10. Clinical trial.pt.
- 11. exp Clinical trials/
- 12. (clin\$ adj25 trial\$).ti,ab.
- 13. [(singl\$ or doubl\$ or trebl\$ or tripl\$) adj25 (blind\$ or mask\$)].ti,ab.

# 6.5.2 Methods Used for Formulating the Recommendations

In order to formulate the recommendations of the selected studies the SIGN system was used as described on the 50 Guideline Developer's Handbook, NHS Scottish Intercollegiate Guidelines Network SIGN. Revised Edition January 2008 (See figure on page 9 of this guideline)



#### **6.6 External Review** 6.6.1 Specialist Review:

Prof. Dr. Tim Wright	Bawden Distinguished Professor and Chair, The Department of Pediatric Dentistry, The University of North Carolina, Chapel Hill, NC USA
Dr. Marie Callen	Private practice, Cincinnati, USA
Dr. Carol Mason	Consultant in Paediatric Dentistry, Great Ormond Street Hospital for Children NHS Trust, London, UK
Prof. Dr. Stephen Porter	Institute Director and Professor of Oral Medicine, UCL Eastman Dental Institute, London, UK
Dr. Nina Skogedal	Specialist in Paediatric Dentistry, National Resource Centre for Oral Health in Rare Medical Conditions (TAKO-centre), Lovisenberg Diakonale Hospital, Oslo, Norway.
Dr. Kari Storhaug	Director dr.odont., National Resource Centre for Oral Health in Rare Medical Conditions (TAKO-centre), Lovisenberg Diakonale Hospital, Oslo, Norway.
Dr. Reinhard Schilke	Department of Conservative Dentistry, Periodontology und Preventive Dentistry, Hannover Medical School, Germany

#### 6.6.2 Patient Group

Patients and representatives from the DEBRA association groups of Australia, Belgium, Canada, Germany, New Zealand and the United Kingdom were invited to review the document in order to make sure that the degree to which the evidence addresses patients' concerns is reflected in the guideline.

#### **6.6.3 Other health care professionals and lay reviewers:**

Anne W Lucky, MD	Acting Director, Division of Pediatric dermatology Cincinnati Children's Hospital. Cincinnati, Ohio, USA Professor of Dermatology and Pediatrics The University of Cincinnati College of Medicine Cincinnati, Ohio USA
Lesley Haynes	Formerly Principal Paediatric Dietitian for EB, Great Ormond Street Hospital for Children, London, UK
Lynne Hubbard RD, MPhil	Specialist Dietitian, St. Thomas' Hospital, London, UK
Christian Fingerhuth	Lay reviewer, Chile



#### 6.7 Pilot

Dr. Victoria Clark	Consultant in Paediatric Dentistry, Birmingham Children's Hospital, UK
Dr. Gabriela Scagnet	Dentist, DEBRA Argentina Universidad de Buenos Aires and Hospital de Odontología Infantil Quinquela Martin Gobierno, Buenos Aires, Argentina
Dr. Mariana Armada	Hospital de Odontología Infantil Quinquela Martin Gobierno, Buenos Aires, Argentina
Dr. Adela Stepanska	Dentist, DEBRA Czech Republic
Dr. Renata Gaillyova	Senior Consultant, Department of Genetics, University Hospital, Brno, Czech Republic
Dr. Sylvia Stepanska	Practical dentist, Brno, Czech Republic

#### **6.8 Patient Involvement**

One patient, Scott O'Sullivan from England, participated during the consensus meeting held in Santiago, Chile in November 2010 expressing his opinion and experience regarding dental treatment. Patients and representatives from 7 DEBRA association groups were invited to review the document in July and August 2011.

#### **6.9 Implementation barriers**

According to the context of implementation of this guideline, some barriers to be considered are:

- Lack of knowledge and training of some health professionals to implement the recommendations
- Lack of patient's adherence to the recommendations.
- Insufficient provision of health services in some parts of the world.

#### 6.10 Further areas of research:

- A more detailed study on the effect of Sucralfate.
- To study the relationship between nutritional state (weight) and oral rehabilitation.
- To study which is the best toothbrush for patients with EB.
- To study the usefulness and safety of using chewing gum with polyol sweeteners such as xylitol to reduce caries in patients with EB.
- Techniques to minimize or improve microstomia.
- Techniques to minimize or avoid vestibule obliteration.
- Which is the best technique to treat vestibule obliteration?
- Is atraumatic orthodontic tooth alignment in patients with RDEB possible?







7

# 7.1 List of abbreviations and glossary

# Abbreviations

EB	Epidermolysis Bullosa	
EBS	EB Simplex	
JEB	Junctional EB	
DEB	Dystrophic EB	
RDEB	Recessive DEB	
DDEB	Dominant DEB	
RDEB, sev gen	Severe generalized RDEB	
SCC	Squamous cell carcinoma	



# Glossary

Alveolar ridge:	Jaw ridges containing the sockets of the teeth.	Ortopantomography	: Dental panoramic radiograph.	
Ankyloglossia:	Tongue tie.	Osseointegrated:	Bone growing right up to the tooth implant surface,	
Buccal mucosa:	Mucous membrane of the inside of the cheek.			
Bulla:	A blister more than 5 mm in diameter (Plural: Bullae).	Pseudosyndactyly:	When two or more digits are fused together. Technically,	
Edentulous:	Having no teeth; toothless.		syndactyly occurs at birth	
Enamel hypoplasia:	Structural defect of the enamel (external layer of the tooth) resulting in a tooth		Therefore, in EB, the term pseudosyndactyly is preferred.	
	or teeth having less than the	Sublingual:	Under the tongue.	
Endodontic:	normal amount of enamel. Sucralfate:		An oral gastrointestinal	
	Root canal treatment.		medication primarily indicated for the treatment	
Epithelial sloughing:	Mucosa shed or cast off.		of active duodenal ulcers.	
Fissure and fossae:	Landmarks on a tooth where the enamel folds inward.	Vestibule:	Space between the lips (or cheek) and teeth.	
Haemostasis:	Process causing the bleeding process to stop.	Vestibuloplasty:	Plastic surgery of the oral vestibule.	
Microstomia:	Reduced mouth opening.			
Mucosa:	Mouth linings.			

# 7.2 Oral Manifestations of EB

The frequency and severity of the oral manifestations of EB vary with the type of disease, however in general the oral mucosal lesions of EB comprise vesiculobullous lesions that vary from small, discrete vesicles to large bullae. These lesions can be distributed on all of the mucosal surfaces. Differences exist with regard to the prevalence and severity of oral involvement among the different EB types, patients with the generalized RDEB being the most severely affected.<sup>19,28</sup>

The hard tissues also present different involvement depending on the form of EB. Patients with JEB present with generalized enamel hypoplasia, and individuals with RDEB and JEB have significantly more caries when compared with other EB types or unaffected controls, while patients with EBS and DDEB do not have an increased caries risk.<sup>19</sup>

#### **EB Simplex**

Although the most recent classification<sup>58</sup> considers 2 major subtypes and 12 minor subtypes of EBS, most of the literature on the oral aspects of EBS precedes this classifications system, hence the following text will consider the oral manifestations of EBS as a group and will only reflect on the subtype when available.

#### **Oral ulcers**

Oral mucosal ulceration was described in 2% of patients with EBS in an early report. A more recent case series reported greater involvement, although oral mucosal involvement was not always determined by direct clinical examination but by a history of oral ulceration.<sup>28</sup> 40.3% of the group of 124 patients with EBS had oral ulcers with 58.6% of those with generalized and 34.7% with localized EB. Oral mucosal involvement was reported to be more common during the perinatal period, but in some patients it persisted during early childhood or even later.<sup>28</sup>

**EBS, localized (EBS-loc)** (previously termed EBS Weber-Cockayne)

There is some dispute as to the frequency of oral mucosal lesions in EBS-loc. Whereas Sedano<sup>59</sup> reported this subtype does not give rise to oral mucosal lesions, Wright reported that 34.7% (33/95) of the patient with localized EBS had a history of or presence of oral mucosal blisters at examination.<sup>28</sup>

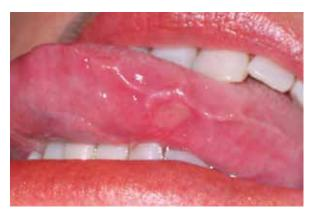

Image 26. Ulcer on the lateral border of the tongue in a patient with EBS.

#### EBS, Dowling-Meara (EBS-DM)

37% of one case series of patients with EBS-DM were noted to have intra-oral soft tissue damage.<sup>5</sup>

#### EBS, other generalized (EBS, gen-nonDM)

(includes patients previously classified as having EBS-Koebner)

A review suggested that this group of patients may have occasional intra-oral blisters that are less severe than those of other EB types. <sup>59</sup>

#### EBS with muscular dystrophy (EBS-MD)

Only one report of this uncommon subtype of EBS included details of oral features. The patient had lost her teeth, which had enamel defects, by the age of 16 years. The mucous membranes were normal.<sup>60</sup>

#### **Junctional EB**

#### Intra-oral soft tissue involvement

Major oral mucosal bullae and areas of granulation tissue seem infrequent,<sup>5,28</sup> although a history of and presence of blisters is high (88.8%).<sup>28</sup> Patients rarely present evidence of severe intraoral scarring.<sup>4,19,28</sup>

#### Peri-oral tissue involvement

Peri-oral and peri-nasal crusted and granular haemorrhagic lesions, which can involve large areas of the face and cause occlusion of the nostrils, tend to develop between the sixth and twelfth month of life in patients with the Herlitz subtype (Image 27). The lesions were noted in all patients with Herlitz JEB and tended to resolve during or after adolescence in patients who survived.<sup>28,59</sup> They are believed to be pathognomonic for JEB-H.<sup>59</sup>

#### **Microstomia**

One case series studied the commissure-tocommissure distance obtaining 39.2mm in Herlitz JEB, 46.7mm in non Herlitz JEB and 44.7mm in the healthy controls. Statistically these differences were not significant.<sup>28</sup>

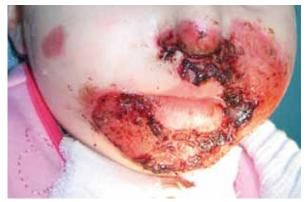

Image 27. Area of peri-oral granulation tissue in a 2 year old patient with JEB

#### Generalized enamel hypoplasia

Generalized enamel hypoplasia has been reported in 40 patients with JEB,<sup>4,19,43,53,61-65</sup> as well as 100% of the patients with JEB in a series of cases (n=6 JEB-H, n=19 JEB-O).<sup>66</sup> Enamel hypoplasia can be observed in panoramic radiographs showing all teeth with thin, abnormal, severely dystrophic enamel formation.<sup>53</sup>

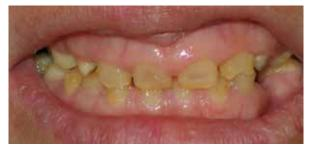

Image 28. Generalized enamel hypoplasia in a patient with JEB

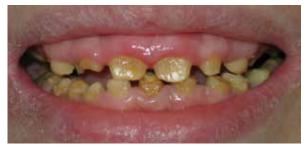

Image 29. Generalized enamel hypoplasia in a patient with JEB

The severity of enamel defects varies between teeth and individuals, in one series 66.7% of the patients demonstrated generalized, rough, pitted enamel hypoplasia while the remaining cases showed generalized thinning and/or furrowing of the enamel.<sup>66</sup>

Herlitz forms of JEB have shown a tendency to have thin ( $\approx$  40µm), prismless enamel.<sup>66,67</sup> Non-Herlitz JEB patients, on the other hand, present a rather thicker but porous enamel with pits. The



prismatic structure was normal but interrupted by marked surface pitting.<sup>66,67</sup>

Enamel hypoplasia have been described in patients with JEB caused by mutations in the genes of laminin-332,  $\alpha$ 6 $\beta$ 4-integrin and type XVII collagen.<sup>67-72</sup>

#### **Failure of eruption**

Failure of teeth eruption has been noted in two reports.<sup>4,43</sup>

#### JEB, Herlitz (JEB-H)

Oral lesions, including a history of, and/or presence of blisters were reported in 83.3% of one group of patients with JEB-Herlitz.<sup>28</sup>

#### JEB, other (JEB-O)

Oral lesions, including a history of, and/or presence of blisters were reported in 91.6% of a group of 12 patients.<sup>28</sup>

JEB, non-Herlitz, localized (JEB-nH loc) (formerly known as generalized atrophic benign EB GABEB, COL XVII mutation)

Most patients develop blisters and ulcers on the oral mucosa during infancy, which can cause difficulties eating and performing oral hygiene; but after puberty the oral mucosal condition tends to ameliorate. Few patients have continuous blister formation on the oral mucous membranes.<sup>73</sup> These blisters heal without scarring.<sup>73</sup>

#### **Dystrophic EB**

**DOMINANT DEB (DDEB)** 

#### Soft tissue involvement

There is no agreement about the extent of oral mucosal involvement in DDEB. One review stated that 20% of patients have oral mucosal bullae,<sup>59</sup> although a case series indicated that 71.1% to 89.6% of patients may have a history of or oral clinical features of oral mucosal blistering (Images 18 and 19).<sup>5,28</sup> Of note, significant scarring, vestibular obliteration and ankyloglossia do not seem to be long-term complications of oral mucosal ulceration / blisters.<sup>28</sup>

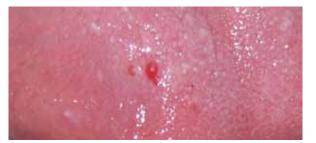

Image 30. Blood filled bullae on the tongue in a patient with pretibial DDEB

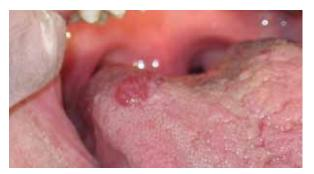

Image 31. Blood filled bullae on the tongue in a patient with DDEB

#### Hard tissue involvement

Patients with DDEB do not seem to be at increased risk of caries.<sup>5,19</sup>

## RECESSIVE DEB (RDEB) RDEB, inversa (RDEB-I)

#### Soft tissue involvement

RDEB inversa subtype is an uncommon form of EB. Patients present with mucosal blistering (especially sublingually), ankyloglossia, absence of tongue papillae and palatal rugae, partial obliteration of the vestibule, microstomia secondary to scarring and mucosal milia.<sup>5,74,75</sup> Of note oesophageal involvement and dysphagia affected 90% of one group of 10 patients.<sup>74</sup>

#### Hard tissue involvement

A significantly higher prevalence of caries (DMFS 50.9) than the control group (DMFS: 12.8) was reported in a study of 10 patients. Enamel abnormalities have only been reported in 1 of 14 patients having a localized enamel defect of one tooth.<sup>74</sup>

#### **Generalized RDEB**

The following text includes all patients with both generalized forms of RDEB ('severe generalized', previously called Hallopeau-Siemens: HS and 'generalized other').

#### Soft tissue involvement

The oral mucosa of patients with generalized RDEB is reported to be extremely friable and may slough off easily when touched.<sup>45</sup> Recurrent oral mucosal blistering is common, affecting almost all patients.<sup>9,11,16,22,27,30,36,51,76</sup> The blisters may be fluid- or blood-filled and arise at any oral mucosal surface, especially the tongue (Images 32-35).<sup>22</sup>

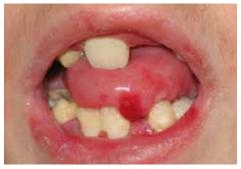

Image 32. Blood filled bullae on the tongue of a patient with RDEB

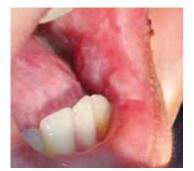

Image 33. Bullae on the buccal mucosa of a patient with RDEB

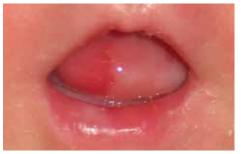

Image 34. Serous bullae covering 3/5 of the tongue of a newborn with RDEB

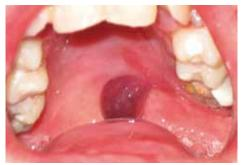

Image 35. Blood filled bullae on the palate of a patient with RDEB



#### **Denuded tongue**

Tongue papillae are absent.4,5,7,9,18,22,28,30,36,41

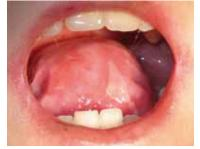

Image 36. Absence of tongue papillae in RDEB

#### Ankyloglossia

Ankyloglossia presumably secondary to ulceration is common, indeed may affect all patients.<sup>1,4,5,7,12,16,18,19,22,23,28,31,77</sup>

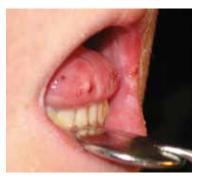

lmage 37. Ankyloglossia in RDEB

#### **Vestibule obliteration**

The scarring of generalized RDEB can give rise to obliteration of the labial and buccal vestibules<sup>4,7,9,11,12,18,19,22,23,27,28,31,36,41</sup> and hence has the potential to compromise oral hygiene procedures, dental treatment and the wearing of removable prosthetic appliances.

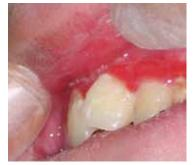

Image 38. Obliteration of the labial vestibule in RDEB

#### Microstomia

Progressive<sup>5,78</sup> microstomia affects almost all patients with generalized RDEB (Image 27).<sup>1,4-</sup>7,11,12,16,18,19,22,27,28,36,41,45,51,77 Microstomia is not unique to generalized RDEB, it migh t also be present less severely in RDBE-Inversa and Herlitz subtype of JEB.<sup>5,19</sup> The degree of microstomia of patients with generalized RDEB has been reported to be severe in over 80% of affected individuals.<sup>1,7,22,23,31,41,45,51</sup>

The exact cause of microstomia of generalized RDEB is not known although it seems likely that it reflects the scarring of the buccal and labial mucosa and commissures.<sup>1,5,9,28</sup>

The microstomia of generalized RDEB gives rise to a wide variety of functional problems that include difficulties in eating, speech, and oral hygiene maintenance. Additionally dental treatment and general anaesthesia can be complicated and the aesthetics of the lower face compromised.<sup>19,22,25,36,79</sup>

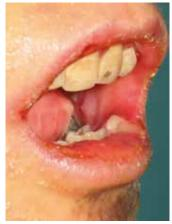

Image 39. Limited mouth opening in RDEB



#### **Cancer risk**

Squamous cell carcinoma (SCC) has been described as the leading cause of death in patients with EB.<sup>80</sup> Few cases affecting the oral cavity have been reported. The tongue is the most commonly affected site, although tumours on the lip and the hard palate have also been reported. The age of diagnosis has ranged from 25 to 54 yeas of age. At least three cases have been lethal.<sup>5,28,77,81</sup>

#### Periodontal disease:

Extensive plaque deposits have been reported on most patients.<sup>4,11,16,27,41,45</sup> Mean plaque score measured using a modification of the index of O'Leary revealed higher values for patients with DEB (n=23; 18 RDEB, 5 DDBE) in the primary (33.7  $\pm$  31.3) and secondary dentitions (28.6  $\pm$ 31.6) when compared to a control group (1.8  $\pm$ 3.3 / 4.6  $\pm$  5.6 respectively).<sup>20</sup>

Mean gingivitis scores (using the simplified gingival index) have been found to be significantly greater in patients with DEB (n=23; 18 RDEB, 5 DDEB) in both primary (21.5  $\pm$  29) and permanent dentitions (27.5  $\pm$  34.9) when compared to a control group (0.00 / 2 $\pm$ 4.6 respectively).<sup>20</sup> There does not appear to be an increased risk of periodontal membrane and bone involvement in RDEB.<sup>27,36</sup>

#### **Caries:**

Patients with RDEB have significantly higher caries scores (DMFT, DMFS, combined DMFS with dmfs and combined DMFT with dmft) than control patients (Images 28 and 29).<sup>5,12,19,20</sup> Occasional patients have been reported to have cellulitis secondary to periapical infection.<sup>30</sup>

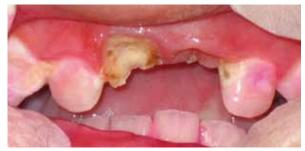

Image 40. Severe caries in a 12 year old patient with RDEB

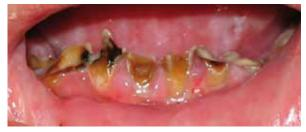

Image 41. Severe caries in a 20 years old patient with RDEB

#### **Occlusal abnormalities**

A variety of occlusal anomalies have been described in RDEB including increased overjet and overbite,<sup>22</sup> severe crowding,<sup>12,22,49</sup> cross bite molar relationship<sup>12</sup> and class II skeletal malocclusion.<sup>22,48</sup> Some of the anomalies may be due to reduced alveolar arches (secondary to growth retardation) and collapse of the dental arches (secondary to soft tissue scarring).<sup>8</sup> A cephalometric study of 42 patients with RDEB found a significantly smaller jaws in these patients<sup>50</sup> thus adding weight to the suggestion that significant dento-alveolar disproportion and dental crowding are features of RDEB.

#### **Dental maturity**

Two studies have been published on dental maturity and dental development in patients with RDEB finding no significant delay.<sup>82,83</sup>



#### **Facial Growth**

The cephalometric analysis of 42 patients with RDEB-HS indicated that this subtype of EB gives rise to a significantly reduced maxillary length, mandibular length, middle facial height and lower facial height when compared to the published normal values. Saddle and nasolabial angles are significantly greater in RDEB than normal.<sup>50</sup> The changes in facial skeleton may reflect reduced nutritional intake (feeding problems) and subsequent reduced bone growth.<sup>50</sup> Additionally, or alternatively, peri-oral soft tissue scarring during early childhood may result in reduced size of the jaws.<sup>84</sup>

#### Bone atrophy / osteoporosis

Osteoporosis has been increasingly identified in patients with this form of RDEB in recent years.<sup>56</sup> Radiographic records and computerized tomography scans of the jaw revealed extensive bone atrophy of the jaws in 6 out of 6 patients.<sup>31</sup> During surgery the alveolar ridges of these patients were found to be atrophic in all cases.<sup>23,31</sup>

#### **Kindler Syndrome.**

Kindler syndrome has only recently been added as part of the classification of EB.<sup>58</sup> Only few case reports of patients with Kindler syndrome describe their oral features.<sup>34,85-90</sup>

The evidence suggests that patients with Kindler syndrome can present with fragile mucosa, microstomia and partial vestibule obliteration, although microstomia was not identified in all patients with Kindler syndrome.<sup>34,85,86</sup> Special attention has been given to periodontal disease, which was initially reported in two patients.<sup>34,88</sup> Thereafter a series of 18 patients was compared to healthy controls, revealing that patients with Kindler syndrome have a higher prevalence (72% v/s 46%), earlier onset and faster progression of periodontitis.<sup>85</sup> Squamous cell carcinoma of the hard palate has also been reported in a patient with this condition.<sup>86</sup>

# 7.3 General information on EB

Inherited Epidermolysis Bullosa (EB) comprises a group of genetically and clinically heterogeneous diseases characterized by the formation of blisters and erosions on skin and mucous membranes following minor traction or trauma.<sup>26</sup> It is caused by mutations in the genes encoding proteins of the dermal-epidermal adhesion zone.<sup>91</sup>

#### 7.3.1 Classification of EB

EB presents a wide range of clinical phenotypes with over 1000 mutations identified in 13 structural genes. Classification schemes were first introduced by Pearson in 1962.<sup>92</sup> Since then various consensus classifications have been published.<sup>58,93,94</sup>

The current classification scheme begins with the separation of EB into 4 major types based on the level of blister formation into EB simplex (EBS, intraepidermal), Junctional EB (JEB), dystrophic EB (DEB, dermolytic) and Kindler syndrome (mixed levels). Patients are then separated by major and minor EB subtypes. The expanded classification scheme includes: 4 types, 7 major subtypes and 33 minor subtypes.<sup>58</sup> A summary of this classification system is presented in Table 1.

TABLE 1. SIMPLIFIED CLASSIFICATION SCHEME OF THE EB SPECTRUM
--

Major EB types		Major subtypes	Target protein	Minor subtypes
		Suprabasal EBS	Plakophilin-1 Desmoplakin	3 subtypes
EB Simplex E	EBS	Basal EBS	Keratin 5 and 14 Plectin Integrin α4β6	9 subtypes
		JEB-Herlitz	Laminin 332	-
Junctional EB JEB	JEB	JEB, other	Laminin 332 Type XVII collagen Integrin α4β6	6 subtypes
Dystrophic EB	DEB	Dominant DEB	Type VII collagen	6 subtypes
		Recessive DEB	Type VII collagen	7 subtypes
Kindler Syndrome	-	-	Kindlin-1	-





#### 7.3.2 General clinical manifestations

The hallmark feature of inherited EB is mechanical fragility of the skin and the appearance of vesicles and bullae.<sup>36</sup> In most forms of EB, tense blisters form with clear, colourless exudate or occasionally haemorrhagic fluid, eventually giving rise to eroded areas.<sup>26</sup> The blisters and erosions can occur as result of trauma but may also arise spontaneously<sup>36</sup> and can be exacerbated by sweating and warmer climates<sup>33</sup>. Other findings include milia, dystrophy or absence of nails, alopecia, exuberant granulation tissue, congenital absence of skin, palmoplantar keratoderma, mottled pigmentation, and pigmented naevi.<sup>26</sup>

Secondary skin lesions are cutaneous atrophy, scarring, pigmentary abnormalities, webbing and contractures can each arise secondary to the vesiculobullous and erosive lesions.<sup>26</sup>

#### EB and cutaneous squamous cell carcinoma

Squamous cell carcinoma (SCC) of the skin is one of the most severe complications of EB, starting to arise in early adulthood in patients with the severe forms of EB, notably RDEB. SCC can present as a non-healing, crusted erosion with little or no palpable dermal component, similar to other wounds on the skin, or mimic areas of granulation tissue.<sup>26</sup> (Image 33)

#### **Ocular findings in EB**

The most common ocular findings in patients with EB include corneal blisters and erosions, corneal scarring, pannus formation, limbal broadening, conjunctival blisters and erosions, symblepharon, eyelid blisters and scars, ectropion and lacrimal duct obstruction. Marked visual impairment can result form repeated injury to the cornea, especially if scarring develops.<sup>26</sup>

#### Ear, nose and throat in EB

Signs and symptoms in the upper respiratory tract in patients with EB can include weak or hoarse cry, dysphonia, inspiratory stridor, soft tissue oedema, vesiculation or blistering of all tracheolaryngeal structures and ulceration, thickening and scarring of the true and false vocal cords.<sup>26</sup>

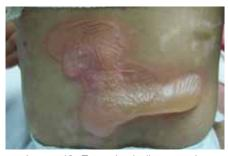

Image 42. Extensive bullae covering the back of a patient with RDEB

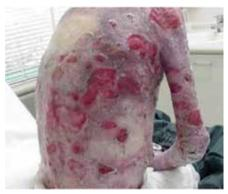

Image 43. Ulceration and scarring in JEB

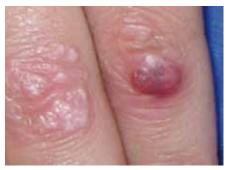

Image 44. Blister in EBS

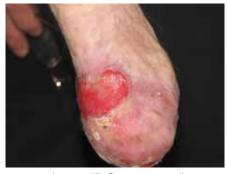

Image 45. Squamous cell carcinoma in RDEB



#### Dysphagia and oesophageal strictures

EB-associated strictures may arise anywhere in the oesophagus and vary in length and shape (Image 34). Over time, intraluminal bullae, web formation and strictures result in progressive dysphagia with all its consequences, including severe malnutrition, growth impairment, and the risk of aspiration and pneumonia. Dysphagia can present at as early as 10 months, with an average of onset at  $48 \pm 34$  months.<sup>95</sup>

#### Lower gastrointestinal tract complications

The most common lower gastrointestinal complaint is chronic constipation in patients with the more severe EB subtypes. <sup>26</sup>

#### Malnutrition

Nutritional compromise is directly proportional to the severity of EB and occurs mainly in generalized form of recessive dystrophic EB (RDEB) and junctional EB.<sup>96-98</sup>

#### Acral deformities

Pseudosyndactyly is the most visible extra cutaneous complication of inherited EB and is primarily seen in RDEB. These progressive deformities can cause marked functional disability.<sup>26</sup> (Images 47 and 48)

#### Anaemia

Anaemia occurs in patients with severe EB, particularly RDEB-HS and JEB-H. In most patients the anaemia is multifactorial in origin. Contributing factors include chronic blood, iron and protein loss from open wounds on the skin and poor intake and gastrointestinal absorption of iron and other nutrients.<sup>26</sup>

#### Cardiomyopathy

Dilated cardiomyopathy was reported in 9.8% of a series of 61 patients with RDEB with a mean age of confirmation of diagnosis of 8.7 years.<sup>99</sup>

#### Osteoporosis and osteopenia

A study of 39 children indicated that patients with RDEB and JEB had lower bone mineral density scores than control children.<sup>56</sup> In this study a correlation was noted between low bone mass and reduced body mobility.

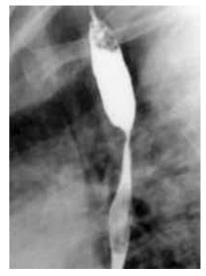

Image 46. Severe oesophageal stenosis in a patient with RDEB.

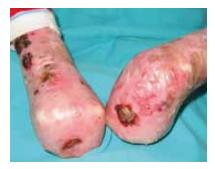

Image 47. Mitten deformities in RDEB

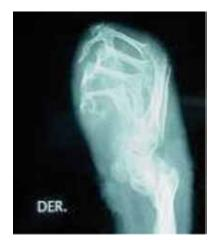

Image 48. Mitten deformities in RDEB



#### 7.3.3 Management

A systematic review of randomized controlled trials of treatments for inherited forms of EB was published in 2008.<sup>100</sup> Up to the 1<sup>st</sup> of April 2007, the researchers identified 5 randomized doubleblind placebo controlled crossover trials. None of the studies showed a benefit of the intervention over placebo.<sup>100</sup>

There is still no reliable trial evidence for interventions in inherited EB. Gene, protein and cell therapies are being researched, but until reliable evidence becomes available, most treatment of EB is directed towards preventative, supportive, symptomatic and palliative goals.

#### **Prevention of blisters**

Protection of the fragile skin of EB is of utmost importance. A cool environment and skin lubrication can help lessen blister formation. Sheepskin is used for padding car seats, infant seats and other surfaces. Young children should not been picked up under the arms, but be lifted from the bottom and the back of the neck. Clothing should be made of soft fabric and simple design.<sup>26</sup>

#### Management of EB wounds

Most EB wound care techniques consist of multiple layers of bandages or sterile nonadherent materials (Images 49 to 51). Dressings are changed on a daily basis or every second day. Blisters must be drained, ideally under sterile conditions, to prevent them enlarging and giving rise to larger erosions.<sup>33</sup>

Dressings should aim to maintain appropriate moisture, be non adherent, atraumatic, promote a healthy wound bed, reduce pain and increase speed of re-epithelialization.

#### **Surgical interventions**

Patients with EB, especially RDEB, often require surgery within the oral cavity, gastrointestinal tract and on the hands. Among the challenges for anaesthesiologists are microstomia, ankyloglossia, intra-oral blistering and sloughing; and the possible need for tracheostomy. When procedures under general anaesthesia are planned, it is best to coordinate as many interventions as possible to avoid repeated anaesthesia.<sup>26</sup>

#### Anaesthetic management

Anaesthetic management of patients with EB presents several difficulties as a result of mucosal fragility, severe scarring of all tissues and oesophageal strictures increasing the risk of regurgitation and aspiration during anaesthesia. Coordinated care with dermatologists, surgeons and nurses is essential for anaesthesia and perioperative management in patients with RDEB.<sup>57</sup>

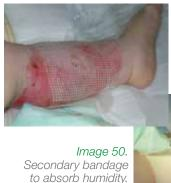

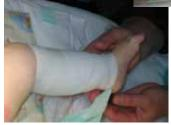

Image 49. Primary bandage

Image 51. Gauze wrap to keep badages in place.



#### TABLE 2. ANAESTHETIC MANAGEMENT SPECIAL CONSIDERATIONS IN EPIDERMOLYSIS BULLOSADD

Anaesthetic managemen			
General	No adhesive of any type should be used 30,57		
	Pressure points should be protected with Vaseline or soft gauze <sup>101</sup>		
Patient positioning and	Patients should place themselves on the operating table if possible <sup>101</sup>		
moving	Stretcher should be padded with sheepskin or a wool blanket 1,30,57		
	Transfer and position changing should be done by moving the sheepskin or blanket, not by lifting the patient <sup>57</sup>		
Tourniquet	Placed over a gauze wrapped around the extremity or minimal manual occlusion with lubricated hands <sup>57,101</sup>		
Intravenous line securing	Vaseline gauze should be placed between skin and intravenous hub and securely wrapped with self adherent, non-adhesive elastic bandages around the extremity. <sup>1,30,57,101</sup> Wrist can be secured using a foam padded wrist support board.		
Instrument preparation	Facemask, endotracheal tube and nasal cannula need to be well lubricated. Contact surfaces need to be covered with several layers of Vaseline gauze or Mepliex ®.41,57,101		
Airway management	For safely maintaining an airway further bullae must be avoided. <sup>101</sup>		
Surgical site	Should not be scrubbed vigorously, disinfection solutions should be poured on or gently dabbed on the skin. <sup>57</sup>		
Monitoring	Clip-type is the pulse oximetry appliance of choice. Other techniques include standard disposable finger/toe probe with the adhesive part cut off and wrapped with gauze. <sup>1,57</sup>		
	For the electrocardiogram the adhesive part can be cut off, allowing only the lubricated central portion to contact the patient's skin. <sup>1,57</sup> This can be secured wir non adhesive dressings such as Mepilex $\mathbb{R}$ . <sup>41</sup>		
	Non-invasive blood pressure cuff should be applied over an extremity wrapped with bandages or cotton. <sup>1,57,101</sup>		
Complications	In a review of 121 surgical procedures no death or other major perioperative anaesthetic complication occurred. <sup>57</sup> Fatal oesophageal perforations have been noted twice in previous case series. <sup>101</sup>		
	Most common postoperative complication is the development of new blisters. <sup>57</sup> Significant injury after poor handing can occur when inexperienced members of the team are not aware of the risks of handling patients with EB, e.g. inadvertent taping of the eyelid. <sup>101</sup>		
	Fibre optic tracheal intubation can be required in severe cases due to limited mouth opening and contractures of the neck. <sup>57</sup>		
	Maxillary alveolar process fracture secondary to laryngoscopy was reported in a patient with severe generalized RDEB with poor bone health, severe microstomia and prominent upper incisors. <sup>25</sup>		

<sup>D</sup> The present document is not a systematic review neither a guideline on anaesthetic management in EB. The list of special considerations during general anaesthesia is a result of a non systematic literature review aimed only at giving the dentist an insight on the precautions during surgery.



# Musculoskeletal complications – hand surgery

#### Non-surgical interventions:

It is a common practice to mechanically separate the digits with gauze wraps on a daily basis in an attempt to prevent, minimize or delay the EB-associated pseudosyndactyly. Passive and active range exercises are also encouraged.<sup>26</sup>

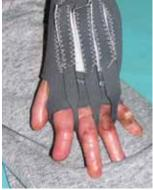

*Image 52.* Splint to prevent Webbing in RDEB

#### **Surgical interventions:**

A number of surgical interventions have been described. Postoperative recurrence however is common and procedures need to be repeated about every 2 years if optimal function is to be maintained.<sup>26</sup>

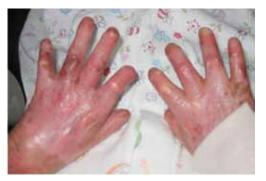

*Image 53.* Postoperative results of hand surgery in a patient with RDEB

#### Nutritional support

Proactive nutritional support aids resistance to infection, growth and sexual maturation, wound healing and overall quality of life. Adequate energy intake may be unachievable without the frequent consumption of fermentable carbohydrates, especially sucrose. Unfortunately this is a risk factor for caries. It is thus important that dietitians and dentists work as part of the multidisciplinary team, giving sensible advice to limit consumption of sweets to the end of meals, discouraging sipping of sugary drinks between meals and giving appropriate advice regarding the prescribing of fluoride supplements and chlorhexidine.<sup>98</sup>

#### 7.3.4 Quality of Life in EB

A qualitative study with semi-structured interviews published by Scheppingen and co-workers<sup>102</sup> found following as the main areas children with EB experienced problems:

1. Having an itchy skin. This was the most frustrating problem in patients with the severe types, entailing a physical, psychological and social burden.

Being in pain. There were three main aspects of pain: (1) pain related to treatments such as changing dressings, (2) activity related pain: I.e. eating or walking, (3) experience of pain is the fear of having pain, which can be a substantial problem in all cases.

3. Having difficulties with participation / joining others.

4. The visibility of the disease: being teased / stared at and concerns about appearance.

5. The feeling of being different, lack of understanding by others.

A Quality of Life Questionnaire specific for patients with EB (QOLEB) was developed by Frew, Murrell and co-workers. <sup>103</sup> The questionnaire contains 17 items and has proven to be a valid and reliable measurement tool. It can be used to monitor quality of life and to identify dimensions of QOL as targets for interventions and research.

# 7.4 Exercises for Mouth, Jaw and Tongue

#### **Exercises for Mouth and Jaw**

Jane Leathwood, Senior Physiotherapist, St Thomas' Hospital, UK.

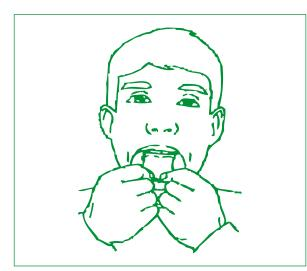

Open your mouth. Put your thumbs under your upper teeth and your index fingers on your lower teeth. Gently stretch your mouth open.

Repeat 10 times.



Turn the corners of your mouth up. Repeat **10** times.

i.

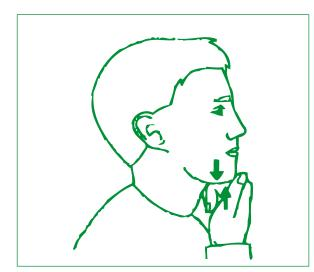

Push your lower jaw down, while resisting movement with your hand. Repeat **10** times.



Ralse your eyebrows. Repeat 10 times.





# Exercises for the mouth and tongue

#### Janice Carrera, social-worker, UK Jane Leathwood, Senior Physiotherapist St Thomas' Hospital.

It is most important that exercises of the mouth and tongue are included in the daily routine even if there is no existing problem. This is to help with the progressive contraction of the mouth and fixation of the tongue.

The exercises should be combined with daily teeth cleaning.

- 1. Stick the tongue out as far as possible then
  - Move it upwards and downwards
  - Move it from side to side

This should be done even if the tongue does not move very much



2. Open the mouth as wide as possible widthways using the fingers to gently stretch the corners

• Open as wide as possible to form an 'O'

These exercises are important to keep the lips supple and to make visits to the dentist easier





# References



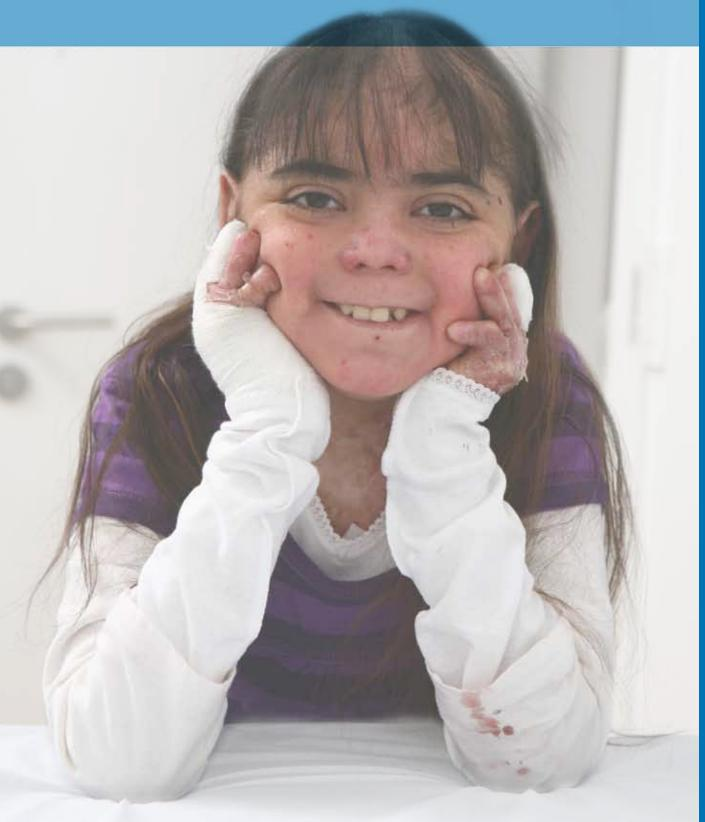



- Stavropoulos, F. & Abramowicz, S. Management of the oral surgery patient diagnosed with epidermolysis bullosa: report of 3 cases and review of the literature. *J.Oral Maxillofac.Surg.* 66, 554-559 (2008).
- Skogedal, N., Saltnes, S., & Storhaug, K. Recessive dystrophic epidermolysis bullosa (RDEB) Caries prevention and preventive extractions of molars. Clinical presentation of 3 cases. 2008. Ref Type: Conference Proceeding
- Louloudiadis, A. K. & Louloudiadis, K. A. Case report: Dystrophic Epidermolysis Bullosa: dental management and oral health promotion. *Eur.Arch.Paediatr.Dent.* **10**, 42-45 (2009).
- Crawford, E. G., Jr., Burkes, E. J., Jr., & Briggaman, R. A. Hereditary epidermolysis bullosa: oral manifestations and dental therapy. *Oral Surg.Oral Med.Oral Pathol.* 42, 490-500 (1976).
- Wright, J. T. Oral Manifestations of Epidermolysis Bullosa in Epidermolysis Bullosa. Clinical, Epidemiologic, and Laboratory Advances and the Findings of the National Epidermolysis Bullosa Registry. 236-256. The Johns Hopkins University Press, Baltimore (1999).
- Finke, C., Haas, N., & Czarnetzki, B. M. [Value of dental treatment in interdisciplinary management of a child with epidermolysis bullosa dystrophica hereditaria (Hallopeau-Siemens)]. *Hautarzt* 47, 307-310 (1996).
- Azrak, B., Kaevel, K., Hofmann, L., Gleissner, C., & Willershausen, B. Dystrophic epidermolysis bullosa: oral findings and problems. *Spec.Care Dentist.* 26, 111-115 (2006).
- Wright, J. T., Fine, J. D., & Johnson, L. Hereditary epidermolysis bullosa: oral manifestations and dental management. *Pediatr. Dent.* 15, 242-248 (1993).
- Boyer, H. E. & Owens, R. H. Epidermolysis bullosa: a rare disease of dental interest. Review of the literature and report of a case. *Oral Surg.Oral Med.Oral Pathol.* 14, 1170-1177 (1961).
- Nowak, A. J. Oropharyngeal lesions and their management in epidermolysis bullosa. *Arch.Dermatol.* **124**, 742-745 (1988).
- Olsen, C. B. & Bourke, L. F. Recessive dystrophic epidermolysis bullosa. Two case reports with 20-year followup. *Aust.Dent.J.* 42, 1-7 (1997).
- De Benedittis, M., Petruzzi, M., Favia, G., & Serpico, R. Orodental manifestations in Hallopeau-Siemens-type recessive dystrophic epidermolysis bullosa. *Clin.Exp.Dermatol.* 29, 128-132 (2004).

- Lozada-Nur, F., Kopick, M., Mendez, M., McGuirre, J., & Ortega, E. Guidelines for patients with oral epidermolysis bullosa (EB): dental and oral care. 1997. Ref Type: Pamphlet
- Cagirankaya, L. B., Hatipoglu, M. G., & Hatipoglu, H. Localized epidermolysis bullosa simplex with generalized enamel hypoplasia in a child. *Pediatr.Dermatol.* 23, 167-168 (2006).
- 15. Momeni, A. & Pieper, K. Junctional epidermolysis bullosa: a case report. *Int.J.Paediatr.Dent.* **15**, 146-150 (2005).
- Silva, L. C., Cruz, R. A., Abou-Id, L. R., Brini, L. N., & Moreira, L. S. Clinical evaluation of patients with epidermolysis bullosa: review of the literature and case reports. *Spec.Care Dentist.* 24, 22-27 (2004).
- Marini, I. & Vecchiet, F. Sucralfate: a help during oral management in patients with epidermolysis bullosa. *J.Periodontol.* 72, 691-695 (2001).
- Siqueira, M. A. et al. Dental treatment in a patient with epidermolysis bullosa. *Spec.Care Dentist.* 28, 92-95 (2008).
- Wright, J. T., Fine, J. D., & Johnson, L. Dental caries risk in hereditary epidermolysis bullosa. *Pediatr.Dent.* 16, 427-432 (1994).
- Harris, J. C., Bryan, R. A., Lucas, V. S., & Roberts, G. J. Dental disease and caries related microflora in children with dystrophic epidermolysis bullosa. *Pediatr.Dent.* 23, 438-443 (2001).
- Oliveira, T. M., Sakai, V. T., Candido, L. A., Silva, S. M., & Machado, M. A. Clinical management for epidermolysis bullosa dystrophica. *J.Appl.Oral Sci.* **16**, 81-85 (2008).
- Serrano, C., Silvestre, F. J., Bagan, J. V., Penarrocha, M., & Alió, J. J. Epidermólisis ampollosa hereditaria: a propósito del manejo odontológico de tres casos clínicos. *Medicina Oral* 6, 48-56 (2001).
- Penarrocha-Diago, M., Serrano, C., Sanchis, J. M., Silvestre, F. J., & Bagan, J. V. Placement of endosseous implants in patients with oral epidermolysis bullosa. *Oral Surg.Oral Med. Oral Pathol.Oral Radiol.Endod.* **90**, 587-590 (2000).
- Oliveira, M. A., Ortega, K. L., Martins, F. M., Maluf, P. S., & Magalhaes, M. G. Recessive dystrophic epidermolysis bullosa--oral rehabilitation using stereolithography and immediate endosseous implants. *Spec.Care Dentist.* **30**, 23-26 (2010).
- George, M., Martinez, A. E., Mellerio, J. E., & Nandi, R. Maxillary alveolar process fracture complicating intubation in a patient with epidermolysis bullosa. *Paediatr.Anaesth.* **19**, 706-707 (2009).



- Lanschützer, C. et al. Life with Epidermolysis Bullosa (EB): Etiology, Diagnosis, Multidisciplinary Care and Therapy Springler,(2008).
- Harel-Raviv, M., Bernier, S., Raviv, E., & Gornitsky, M. Oral epidermolysis bullosa in adults. *Spec.Care Dentist.* 15, 144-148 (1995).
- Wright, J. T., Fine, J. D., & Johnson, L. B. Oral soft tissues in hereditary epidermolysis bullosa. *Oral Surg.Oral Med.Oral Pathol.* **71**, 440-446 (1991).
- Hochberg, M. S., Vazquez-Santiago, I. A., & Sher, M. Epidermolysis bullosa. A case report. *Oral Surg.Oral Med. Oral Pathol.* **75**, 54-57 (1993).
- Album, M. M. et al. Epidermolysis bullosa dystrophica polydysplastica. A case of anesthetic management in oral surgery. *Oral Surg.Oral Med.Oral Pathol.* 43, 859-872 (1977).
- Penarrocha, M. et al. Restoration with implants in patients with recessive dystrophic epidermolysis bullosa and patient satisfaction with the implant-supported superstructure. *Int.J.Oral Maxillofac.Implants.* 22, 651-655 (2007).
- Kramer, S. M. Oral care and dental management for patients with epidermolysis bullosa. *Dermatol.Clin.* 28, 303-9, x (2010).
- Schaffer, S. R. Head and neck manifestations of epidermolysis bullosa. *Clin.Pediatr.(Phila)* **31**, 81-88 (1992).
- 34. Wiebe, C. B., Silver, J. G., & Larjava, H. S. Early-onset periodontitis associated with Weary-Kindler syndrome: a case report. *J.Periodontol.* **67**, 1004-1010 (1996).
- 35. Lai-Cheong, J. E. & McGrath, J. A. Kindler syndrome. *Dermatol.Clin.* **28**, 119-124 (2010).
- Kaslick, R. S. & Brustein, H. C. Epidermolysis bullosa. Review of the literature and report of a case. *Oral Surg.Oral Med.Oral Pathol.* 14, 1315-1330 (1961).
- Wright, J. T. Epidermolysis bullosa: dental and anesthetic management of two cases. *Oral Surg.Oral Med.Oral Pathol.* 57, 155-157 (1984).
- Wright, J. T. Comprehensive dental care and general anesthetic management of hereditary epidermolysis bullosa. A review of fourteen cases. *Oral Surg.Oral Med.Oral Pathol.* 70, 573-578 (1990).
- Lee, H., Al Mardini, M., Ercoli, C., & Smith, M. N. Oral rehabilitation of a completely edentulous epidermolysis bullosa patient with an implant-supported prosthesis: a clinical report. *J.Prosthet.Dent.* **97**, 65-69 (2007).
- 40. Muller, F., Bergendal, B., Wahlmann, U., & Wagner, W. Implantsupported fixed dental prostheses in an edentulous patient

with dystrophic epidermolysis bullosa. *Int.J.Prosthodont.* **23**, 42-48 (2010).

- Lindemeyer, R., Wadenya, R., & Maxwell, L. Dental and anaesthetic management of children with dystrophic epidermolysis bullosa. *Int.J.Paediatr.Dent.* **19**, 127-134 (2009).
- 42. Winter, G. B. & Brook, A. H. Enamel hypoplasia and anomalies of the enamel. *Dent.Clin.North Am.* **19**, 3-24 (1975).
- 43. Brooks, J. K., Bare, L. C., Davidson, J., Taylor, L. S., & Wright, J. T. Junctional epidermolysis bullosa associated with hypoplastic enamel and pervasive failure of tooth eruption: Oral rehabilitation with use of an overdenture. *Oral Surg.Oral Med.Oral Pathol.Oral Radiol.Endod.* **105**, e24-e28 (2008).
- Levy, B. P., Reeve, C. M., & Kierland, R. R. The oral aspects of epidermolysis bullosa dystrophica: a case report. *J.Periodontol.* 40, 431-434 (1969).
- 45. Haas, C. D. Epidermolysis bullosa dystrophica. Report of a case. *Oral Surg.Oral Med.Oral Pathol.* **26**, 291-295 (1968).
- Buduneli, E., Ilgenli, T., Buduneli, N., & Ozdemir, F. Acellular dermal matrix allograft used to gain attached gingiva in a case of epidermolysis bullosa. *J.Clin.Periodontol.* **30**, 1011-1015 (2003).
- Brain, J. H., Paul, B. F., & Assad, D. A. Periodontal plastic surgery in a dystrophic epidermolysis bullosa patient: review and case report. *J.Periodontol.* **70**, 1392-1396 (1999).
- Pacheco, W. & Marques de Sousa, A. R. Orthodontic treatment of a patient with recessive dystrophic epidermolysis bullosa: a case report. *Spec.Care Dentist.* 28, 136-139 (2008).
- Wright, J. T., Childers, N. K., Evans, K. L., Johnson, L. B., & Fine, J. D. Salivary function of persons with hereditary epidermolysis bullosa. *Oral Surg.Oral Med.Oral Pathol.* **71**, 553-559 (1991).
- Shah, H., McDonald, F., Lucas, V., Ashley, P., & Roberts, G. A cephalometric analysis of patients with recessive dystrophic epidermolysis bullosa. *Angle Orthod.* **72**, 55-60 (2002).
- Serrano-Martinez, M. C., Bagan, J. V., Silvestre, F. J., & Viguer, M. T. Oral lesions in recessive dystrophic epidermolysis bullosa. *Oral Dis.* 9, 264-268 (2003).
- Pizzo, G., Scardina, G. A., & Messina, P. Effects of a nonsurgical exercise program on the decreased mouth opening in patients with systemic scleroderma. *Clin.Oral Investig.* 7, 175-178 (2003).
- Carroll, D. L., Stephan, M. J., & Hays, G. L. Epidermolysis bullosa--review and report of case. *J.Am.Dent.Assoc.* **107**, 749-751 (1983).



- Larrazabal-Moron, C., Boronat-Lopez, A., Penarrocha-Diago, M., & Penarrocha-Diago, M. Oral rehabilitation with bone graft and simultaneous dental implants in a patient with epidermolysis bullosa: a clinical case report. *J.Oral Maxillofac. Surg.* 67, 1499-1502 (2009).
- Penarrocha, M. et al. Complete fixed prostheses over implants in patients with oral epidermolysis bullosa. *J.Oral Maxillofac.Surg.* 65, 103-106 (2007).
- 56. Fewtrell, M. S. et al. Bone mineralization in children with epidermolysis bullosa. *Br.J.Dermatol.* **154**, 959-962 (2006).
- 57. Lin, Y. C. & Golianu, B. Anesthesia and pain management for pediatric patients with dystrophic epidermolysis bullosa. *J.Clin.Anesth.* **18**, 268-271 (2006).
- Fine, J. D. et al. The classification of inherited epidermolysis bullosa (EB): Report of the Third International Consensus Meeting on Diagnosis and Classification of EB. *J.Am.Acad. Dermatol.* 58, 931-950 (2008).
- Sedano, H. O. & Gorlin, R. J. Epidermolysis bullosa. Oral Surg. Oral Med. Oral Pathol. 67, 555-563 (1989).
- Niemi, K. M., Sommer, H., Kero, M., Kanerva, L., & Haltia, M. Epidermolysis bullosa simplex associated with muscular dystrophy with recessive inheritance. *Arch.Dermatol.* **124**, 551-554 (1988).
- 61. Sadler, E. et al. [Dental alterations in junctional epidermolysis bullosa--report of a patient with a mutation in the LAMB3-gene]. *J.Dtsch.Dermatol.Ges.* **3**, 359-363 (2005).
- Arwill, T., Olsson, O., & Bergenholtz, A. Epidermolysis bullosa hereditaria. 3. A histologic study of changes in teeth in the polydysplastic dystrophic and lethal forms. *Oral Surg.Oral Med.Oral Pathol.* **19**, 723-744 (1965).
- Gardner, D. G. & Hudson, C. D. The disturbances in odontogenesis in epidermolysis bullosa hereditaria letalis. *Oral Surg.Oral Med.Oral Pathol.* **40**, 483-493 (1975).
- Brain, E. B. & Wigglesworth, J. S. Developing teeth in epidermolysis bullosa hereditaria letalis. A histological study. *Br.Dent.J.* **124**, 255-260 (1968).
- Lazarus, G. S. Collagenase and connective tissue metabolism in epidermolysis bullosa. *J.Invest Dermatol.* 58, 242-248 (1972).
- Wright, J. T., Johnson, L. B., & Fine, J. D. Development defects of enamel in humans with hereditary epidermolysis bullosa. *Arch.Oral Biol.* 38, 945-955 (1993).
- Wright, J. T., Hall, K. I., Deaton, T. G., & Fine, J. D. Structural and compositional alteration of tooth enamel in hereditary epidermolysis bullosa. *Connect.Tissue Res.* **34**, 271-279 (1996).

- McGrath, J. A. et al. Compound heterozygosity for a dominant glycine substitution and a recessive internal duplication mutation in the type XVII collagen gene results in junctional epidermolysis bullosa and abnormal dentition. *Am.J.Pathol.* **148**, 1787-1796 (1996).
- Laimer, M. & Nischler, E. Intraoral disease in Life with Epidermolysis Bullosa (EB): Etiology, Diagnosis, Multidisciplinary Care and Therapy 150-166. Springer, Wien (2008).
- Bauer, J. W. & Lanschuetzer, C. Type XVII collagen gene mutations in junctional epidermolysis bullosa and prospects for gene therapy. *Clin.Exp.Dermatol.* 28, 53-60 (2003).
- Jonkman, M. F., Pas, H. H., Nijenhuis, M., Kloosterhuis, G., & Steege, G. Deletion of a cytoplasmic domain of integrin beta4 causes epidermolysis bullosa simplex. *J.Invest Dermatol.* 119, 1275-1281 (2002).
- Olague-Marchan, M. et al. A disease-associated glycine substitution in BP180 (type XVII collagen) leads to a local destabilization of the major collagen triple helix. *Matrix Biol.* 19, 223-233 (2000).
- Hintner, H. & Wolff, K. Generalized atrophic benign epidermolysis bullosa. *Arch.Dermatol.* **118**, 375-384 (1982).
- Wright, J. T., Fine, J. D., Johnson, L. B., & Steinmetz, T. T. Oral involvement of recessive dystrophic epidermolysis bullosa inversa. *Am.J.Med.Genet.* 47, 1184-1188 (1993).
- Pearson, R. W. & Paller, A. S. Dermolytic (dystrophic) epidermolysis bullosa inversa. *Arch.Dermatol.* **124**, 544-547 (1988).
- Grover, S. Generalised recessive dystrophic epidermolysis bullosa in two sisters. *Indian J.Dermatol.Venereol.Leprol.* 67, 205-206 (2001).
- 77. Reed, W. B. et al. Epidermolysis bullosa dystrophica with epidermal neoplasms. *Arch.Dermatol.* **110**, 894-902 (1974).
- Kramer, S. M., Zillmann, G., Muñoz, A., & San Pedro, P. Universidad de Chile (2006).
- Dougherty, M. E. & Warden, G. D. A thirty-year review of oral appliances used to manage microstomia, 1972 to 2002. *J.Burn Care Rehabil.* 24, 418-431 (2003).
- Fine, J. D. et al. Premature Death in Inherited Epidermolysis Bullosa in *Epidermolysis Bullosa*. *Clinical, Epidemiologic,* and Laboratory Advances and the Findings of the National Epidermolysis Bullosa Registry 206-224. The Johnns Hopkins University Press, (1999).



- Martinez, L., Goodman, P., & Crow, W. N. Squamous cell carcinoma of the maxillary sinus and palate in epidermolysis bullosa: CT demonstration. *J.Comput.Assist.Tomogr.* 16, 317-319 (1992).
- Liversidge, H. M., Kosmidou, A., Hector, M. P., & Roberts, G. J. Epidermolysis bullosa and dental developmental age. *Int.J.Paediatr.Dent.* **15**, 335-341 (2005).
- Kostara, A., Roberts, G. J., & Gelbier, M. Dental maturity in children with dystrophic epidermolysis bullosa. *Pediatr.Dent.* 22, 385-388 (2000).
- Mars, M. & Houston, W. J. A preliminary study of facial growth and morphology in unoperated male unilateral cleft lip and palate subjects over 13 years of age. *Cleft Palate J.* 27, 7-10 (1990).
- Wiebe, C. B. et al. Clinical and microbiologic study of periodontitis associated with Kindler syndrome. *J.Periodontol.* 74, 25-31 (2003).
- Lotem, M. et al. Kindler syndrome complicated by squamous cell carcinoma of the hard palate: successful treatment with high-dose radiation therapy and granulocyte-macrophage colony-stimulating factor. *Br.J.Dermatol.* **144**, 1284-1286 (2001).
- Wiebe, C. B. et al. Kindler syndrome and periodontal disease: review of the literature and a 12-year follow-up case. *J.Periodontol.* **79**, 961-966 (2008).
- Ricketts, D. N., Morgan, C. L., McGregor, J. M., & Morgan, P. R. Kindler syndrome: a rare cause of desquamative lesions of the gingiva. *Oral Surg.Oral Med.Oral Pathol.Oral Radiol. Endod.* 84, 488-491 (1997).
- Ashton, G. H. Kindler syndrome. *Clin.Exp.Dermatol.* 29, 116-121 (2004).
- Hacham-Zadeh, S. & Garfunkel, A. A. Kindler syndrome in two related Kurdish families. *Am.J.Med.Genet.* **20**, 43-48 (1985).
- Fine, J. D., Bauer, E. A., McGuirre, J., & Moshell, A. Epidermolysis Bullosa. Clinical, Epidemiologic, and Laboratory Advances and the Findings of the National Epidermolysis Bullosa Registry The Johnns Hopkins University Press, (1999).
- 92. Pearson, R. W. Studies on the pathogenesis of epidermolysis bullosa. *J.Invest Dermatol.* **39**, 551-575 (1962).
- 93. Fine, J. D. et al. Revised clinical and laboratory criteria for subtypes of inherited epidermolysis bullosa. A consensus report by the Subcommittee on Diagnosis and Classification of the National Epidermolysis Bullosa Registry. J.Am.Acad. Dermatol. 24, 119-135 (1991).

- 94. Fine, J. D. et al. Revised classification system for inherited epidermolysis bullosa: Report of the Second International Consensus Meeting on diagnosis and classification of epidermolysis bullosa. *J.Am.Acad.Dermatol.* **42**, 1051-1066 (2000).
- Castillo, R. O., Davies, Y. K., Lin, Y. C., Garcia, M., & Young, H. Management of esophageal strictures in children with recessive dystrophic epidermolysis bullosa. *J.Pediatr. Gastroenterol.Nutr.* 34, 535-541 (2002).
- Ingen-Housz-Oro, S., Blanchet-Bardon, C., Vrillat, M., & Dubertret, L. Vitamin and trace metal levels in recessive dystrophic epidermolysis bullosa. *J.Eur.Acad.Dermatol. Venereol.* **18**, 649-653 (2004).
- 97. Fine, J. D., Johnson, L. B., Weiner, M., & Suchindran, C. Gastrointestinal complications of inherited epidermolysis bullosa: cumulative experience of the National Epidermolysis Bullosa Registry. *J.Pediatr.Gastroenterol.Nutr.* **46**, 147-158 (2008).
- Haynes, L. Nutritional support for children with epidermolysis bullosa in *Life with Epidermolysis Bullosa (EB): Etiology, Diagnosis, Multidisciplinary Care and Therapy* 258-277. Springer, Wien (2008).
- Sidwell, R. U., Yates, R., & Atherton, D. Dilated cardiomyopathy in dystrophic epidermolysis bullosa. Arch.Dis.Child 83, 59-63 (2000).
- Langan, S. M. & Williams, H. C. A systematic review of randomized controlled trials of treatments for inherited forms of epidermolysis bullosa. *Clin.Exp.Dermatol.* **34**, 20-25 (2009).
- Ames, W. A., Mayou, B. J., & Williams, K. N. Anaesthetic management of epidermolysis bullosa. *Br.J.Anaesth.* 82, 746-751 (1999).
- 102. <<Van Scheppingen, C., Lettinga, A. T., Duipmans, J. C., Maathuis, C. G., & Jonkman, M. F. Main problems experienced by children with epidermolysis bullosa: a qualitative study with semi-structured interviews. Acta *Derm. Venereol.* 88, 143-150 (2008).
- 103. Frew, J. W., Martin, L. K., Nijsten, T., & Murrell, D. F. Quality of life evaluation in epidermolysis bullosa (EB) through the development of the QOLEB questionnaire: an EB-specific quality of life instrument. *Br.J.Dermatol.* **161**, 1323-1330 (2009).

# This is how life feels to people with EB.

Their skin is as fragile as a butterfly's wing. They have Epidermolysis Bullosa, a painful and currently incurable skin blistering condition www.debra-international.org



